

Storkhead box 2 and melanoma inhibitory activity promote oral squamous cell carcinoma progression

Tomonori Sasahira¹, Yukiko Nishiguchi¹, Rina Fujiwara¹, Miyako Kurihara^{1,2}, Tadaaki Kirita², Anja Katrin Bosserhoff³, Hiroki Kuniyasu¹

¹Department of Molecular Pathology, Nara Medical University, Kashihara, Japan

²Department of Oral and Maxillofacial Surgery, Nara Medical University, Kashihara, Japan

³Institute of Biochemistry, Friedrich-Alexander University of Erlangen-Nürnberg, Erlangen, Germany

Correspondence to: Tomonori Sasahira, **email:** sasa@naramed-u.ac.jp

Keywords: STOX2, MIA, metastasis, multidrug resistance, oral cancer

Received: December 15, 2015

Accepted: March 10, 2016

Published: March 30, 2016

ABSTRACT

Background: Storkhead box protein 2 (STOX2) is a transcriptional factor associated with pre-eclampsia with fetal growth restriction. We recently reported that melanoma inhibitory activity (MIA) promotes oral squamous cell carcinoma (OSCC) progression. However, the relationship between STOX2 and MIA remains unknown in malignancies.

Methods: We used immunohistochemistry and PCR to investigate MIA and STOX2 expression in OSCC. We also performed functional analysis in human OSCC cells.

Results: MIA and STOX2 mRNA levels were higher in OSCCs than in normal oral epithelial cells, and upregulation of STOX2 was significantly correlated with overexpression of MIA. Immunostaining for STOX2 was associated with nodal metastasis ($P = 0.0002$) and MIA expression ($P < 0.0001$). Furthermore, MIA expression ($P = 0.0035$) and STOX2 expression ($P = 0.0061$) were associated with poor outcome in OSCCs. *In vitro* analysis using OSCC cells revealed that MIA increased expression of STOX2 by paracrine manner. Moreover, STOX2 accelerated OSCC cell growth, invasion, suppressed apoptosis, and enhanced resistance to paclitaxel, cisplatin, and 5-FU.

Conclusions: Our results suggest that MIA-STOX2 signaling may be a useful diagnostic and therapeutic target in OSCCs.

INTRODUCTION

Head and neck cancer, including oral squamous cell carcinoma (OSCC), is the sixth most common cancer worldwide [1]. In the United States, OSCC is likely responsible for an estimated 8,650 deaths in 2015 [2], and the mortality rate of OSCC in Japan is 3.7 per 100,000 [3]. The overall 5-year survival rate of OSCC has remained at about 50% over the past 30 years [4]. Although paclitaxel, docetaxel, cisplatin, and 5-fluorouracil (5-FU) are regularly used to treat OSCC, multidrug resistance (MDR) of cancer cells has been reported [5–7]. To improve clinical outcomes, early diagnosis and treatment of OSCC will be critical.

Melanoma inhibitory activity (MIA) belongs to the MIA gene family together with the homologous

genes MIA2 and MIA3 [8–10]. MIA3 encodes transport and Golgi organization protein 1 (TANGO) [10]. MIA is a secretory protein and has been implicated in the progression of malignant melanoma [11, 12]. MIA has been reported to promote cell separation, migration, invasion, metastasis, and inhibit cancer cell apoptosis [11–14]. MIA is capable of binding cell surface integrin $\alpha_4\beta_1$ and $\alpha_5\beta_1$, indicating that MIA may act as a ligand for some integrins [15]. We also reported that MIA expression is upregulated by binding of high-mobility group box 1 (HMGB1) and nuclear factor kappa B (NFkB) p65 to the MIA promoter region. Upregulation of MIA accelerated OSCC progression, nodal metastasis, angiogenesis, and lymphangiogenesis by activation of the vascular endothelial growth factor (VEGF) [16, 17]. Furthermore, MIA expression is observed in gastric cancer, pancreatic

cancer, breast cancer, glioma, and chondrosarcoma [8, 18–21]. However, little is known about downstream signaling partners of MIA in malignancies.

Comparison of transcriptional profiles using a cDNA microarray demonstrated that storkhead box protein 2 (STOX2) is downregulated in OSCC cells with *MIA* knockdown (unpublished data). STOX2 is an important paralogue of STOX1, a winged-helix domain-containing transcription factor that participates in trophoblast differentiation [22]. Transcriptional profiling reported aberrant expression of *STOX2* in the neural crest stem cells and pulmonary cells of the offspring of pregnant mouse models of asthmatic inflammation [23, 24]. Moreover, STOX2 expression was reduced in the decidual tissue of patients with fetal growth restriction (FGR) [25]. However, the role of STOX2 in tumors remains unknown. In the present study, we investigated the role of STOX2 in OSCC.

RESULTS

Expression of MIA and STOX2 in oral squamous cell carcinoma specimens

We used qRT-PCR to assess expression of *MIA* and *STOX2* in OSCC (Figure 1A). To avoid the influence of stromal cell *MIA* and *STOX2* expression, microdissected-samples of normal oral epithelium, CIS, and invasive OSCCs were used. Expression of *MIA* and *STOX2* was higher in CIS and OSCC samples than in the normal oral mucosa (both, $P < 0.01$). Expression of *MIA* and was also higher in invasive OSCC than CIS samples (both, $P < 0.01$). Further, *STOX2* expression in tumors was significantly associated with *MIA* expression ($P < 0.0001$, Figure 1B). Next, we used immunohistochemistry to investigate MIA and STOX2 expression in 202 cases of OSCC (Figure 1C–1H). Little to no expression of MIA and STOX2 was detected in normal oral mucosa (Figure 1C and 1E), whereas membranous and/or cytoplasmic MIA and STOX2 was detected in OSCC cells (Figure 1D and 1F). We also confirmed that STOX2 is expressed in stromal plasma cells (Figure 1G and 1H). However, colocalization of STOX2 and MIA was hardly observed in OSCC samples by conventional immunohistochemistry and double immunofluorescent staining (data not shown). Immunostaining of MIA and STOX2 was observed in 42.1% (85/202) and 28.7% (58/202) of patients with OSCC, respectively. The relationship between MIA or STOX2 overexpression and clinicopathological characteristics is described in Table 1. Overexpression of MIA was only associated with nodal metastasis ($P < 0.0001$); this is consistent with the results of our prior report [16]. Immunoreactivity for STOX2 was observed in 44.7% (34/76) of the nodal metastasis-positive cases but only 19.1% (24/126) of the cases without nodal metastasis ($P = 0.0002$). Elevated expression of STOX2

was also correlated with overexpression of MIA in OSCCs ($P < 0.0001$). Of the 85 samples that stained positive for MIA, 43 (50.6%) also expressed STOX2, while of the 117 samples that contained no MIA, only 15 (12.8%) also expressed STOX2. STOX2 was observed in the cell membrane of plasma cells surrounding the OSCC cell nest (Figure 1G and 1H); however, its expression in plasma cells was not significantly associated with clinicopathological characteristics (data not shown).

Association between STOX2 expression and oral squamous cell carcinoma prognosis

Local and nodal recurrence occurred in 68 of the 202 cases. Next, we performed a survival analysis using the Kaplan–Meier method. We found that disease-free survival of MIA-positive patients was significantly shorter than that of MIA-negative patients ($P = 0.0035$; Figure 2A). Moreover, STOX2 expression was associated with a poor OSCC outcome ($P = 0.0061$; Figure 2B). Next, we performed univariate and multivariate Cox proportional hazards analyses. Univariate analysis indicated that T factor ($P = 0.0023$), clinical stage ($P = 0.0115$), nodal metastasis ($P = 0.0098$), MIA expression ($P = 0.0067$), and STOX2 expression ($P = 0.0088$) were associated with poor OSCC outcome. In a multivariate analysis, MIA ($P = 0.0114$) and STOX2 expression ($P = 0.0449$) were independent predictors of disease-free survival in patients with OSCC (Table 2).

Regulation of STOX2 expression by MIA in oral squamous cell carcinoma cells

To validate that OSCC cell lines also exhibited the characteristics observed in clinical samples, we evaluated STOX2 expression in cultured OSCC cells. Expression of STOX2 was higher in OSCC cells than in normal tongue mucosa cells (Figure 3A). Particularly, HSC3, HSC4, and KON cells, which possess invasive and/or metastatic ability, expressed higher levels of STOX2 than did HSC2 and SCC25 cells. Previously, we reported that HSC3 and HSC4 cells overexpress MIA [16, 17]. As we observed that expression of STOX2 correlated with MIA overexpression in OSCCs, we sought to investigate the possibility that MIA upregulates STOX2. We used siRNA to knockdown *MIA* expression in HSC3 and HSC4 cells and observed resultant reduction in STOX2 expression (Figure 3B). Furthermore, STOX2 expression levels were restored by treatment with *MIA* siRNA and *STOX2* transfection (Figure 3B). Although *MIA* did not significantly change in *STOX2* promoter activity (Figure 3C), STOX2 expression levels were increased or decreased under recombinant protein or antibody treatment for MIA in OSCC cells (Figure 3D). These results suggested that MIA increases the STOX2 expression levels by paracrine manner in OSCC cells.

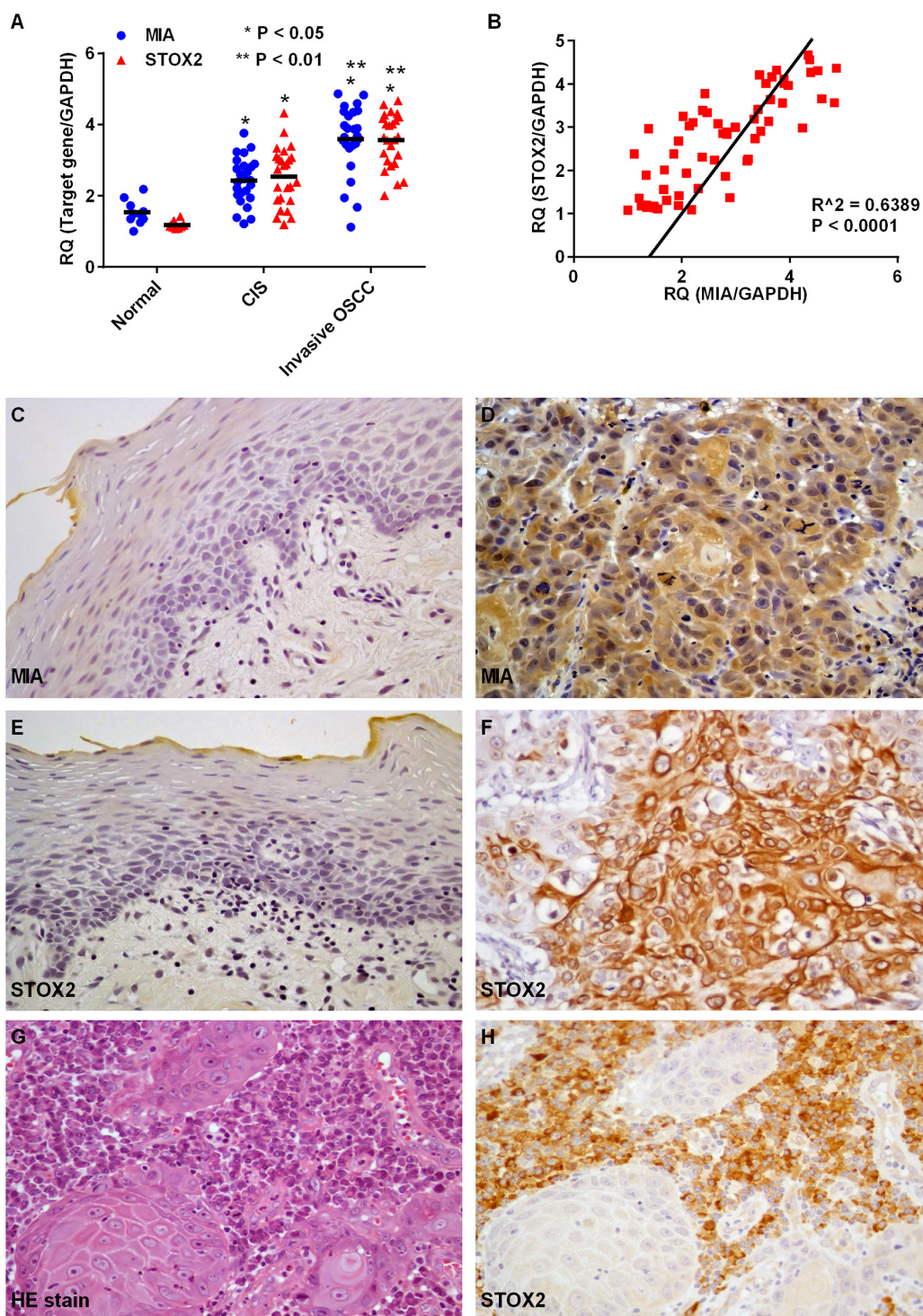

Figure 1: Expression of MIA and STOX2 in human OSCC cases. **A.** Gene expression analysis using cDNA obtained by laser capture microdissection (LCM) in normal epithelium of the oral cavity and oral squamous cell carcinoma (OSCC). Levels of *MIA* and *STOX2* expression in carcinoma *in situ* (CIS) ($P < 0.05$) and invasive OSCC ($P < 0.01$) cases were high compared with that in the normal oral mucosa. Further, *MIA* and *STOX2* expression in patients with invasive OSCCs were higher than in patients with CIS ($P < 0.05$). **B.** Overexpression of *STOX2* was significantly associated with upregulation of *MIA* in OSCCs ($P < 0.0001$). **C–H.** Immunostaining of MIA and STOX2 in human OSCC cases. Weak and/or no expression of MIA (C) and STOX2 (E) were found in tumor free oral mucosa. Expression of MIA (D) and STOX2 (F) were observed in OSCCs. (G) Stromal plasma cells surrounding the OSCC cell nest. (H) Immunostaining of STOX2 was found in stromal plasma cells. Original magnification was 400 $\times$. HE; hematoxylin and eosin

Table 1: Relationship between MIA or STOX2 expression and clinicopathological parameters in OSCCs

Parameters	MIA		STOX2	
	negative	positive	negative	positive
Gender				
Male	80	55	93	42
Female	37	30	51	16
<i>P</i> value	0.6504		0.3242	
Age				
<=65	46	36	57	25
>65	71	49	87	33
<i>P</i> value	0.6666		0.7517	
Site				
Tongue	55	41	68	28
Gingiva	38	32	49	21
Other	24	12	27	9
<i>P</i> value	0.3713		0.8569	
Histological differentiation*				
Well	54	45	63	36
Moderately	50	34	66	18
Poorly	13	6	15	4
<i>P</i> value	0.4939		0.0622	
T classification				
Tis, T1	14	11	14	11
T2	29	22	38	13
T3	44	19	44	19
T4	30	33	48	15
<i>P</i> value	0.0906		0.2705	
Clinical stage				
I	14	11	14	11
II	29	16	37	8
III	41	20	43	18
IV	33	38	50	21
<i>P</i> value	0.0786		0.1370	
Nodal metastasis				
Negative	92	34	102	24
Positive	25	51	42	34
<i>P</i> value	< 0.0001		0.0002	

(Continued)

Parameters	MIA		STOX2	
	negative	positive	negative	positive
MIA				
Negative	-	-	102	15
Positive	-	-	42	43
<i>P</i> value	-	-	<0.0001	

Relationship between STOX2 expression and each parameters were calculated by χ^2 test or Fisher's exact test. T classification and clinical stage were classified according to the TNM classification.

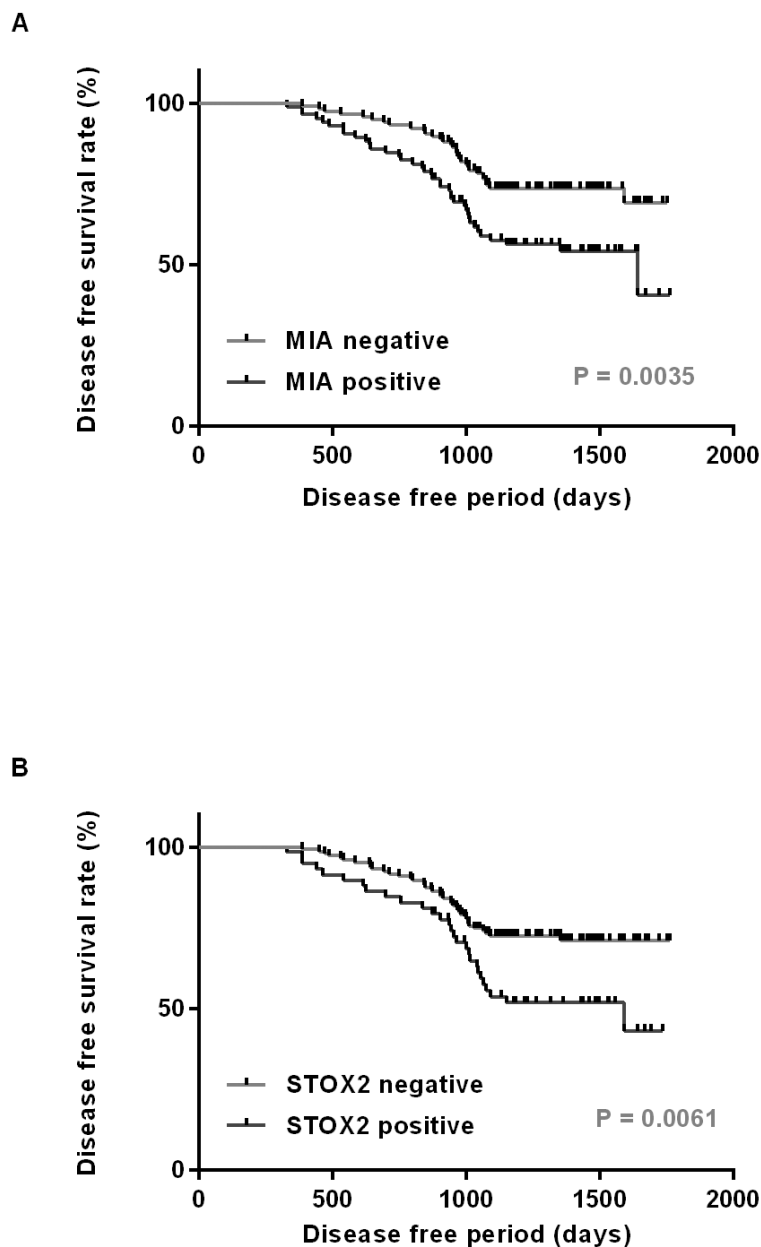

Figure 2: Disease free survival curve in OSCC cases. Disease free survival was calculated by Kaplan–Meier method. The cases with expression of MIA **A**, and STOX2 **B**, had significantly worse prognosis than did those with tumors negative for these expressions ($P = 0.0035$ and $P = 0.0061$, respectively).

Table 2: Univariate and multivariate analysis of disease free survival

Parameters	Univariate analysis			Multivariate analysis		
	HR	95% CI	P value	HR	95% CI	P value
Gender						
M	1.00					
F	1.2081	0.7318–1.9571	0.4526			
Age						
≤65	1.00					
>65	0.8406	0.5215–1.3705	0.4812			
Site						
Tongue	1.00					
Other	1.1741	0.7290–1.9081	0.5100			
Histology						
Well	1.00					
Mod, Por	0.8258	0.5105–1.3300	0.4307			
T factor						
Tis-3	1.00			1.00		
T4	1.9362	1.2021–3.1397	0.0067	1.4427	0.8294–2.5103	0.1938
Clinical stage						
I–III	1.00					
IV	1.5797	0.9738–2.5453	0.0638			
Nodal metastasis						
Negative	1.00			1.00		
Positive	1.8821	1.1667–3.0363	0.0098	1.1509	0.6142–2.1261	0.6576
MIA						
Negative	1.00			1.00		
Positive	2.1513	1.3219–3.4696	0.0023	6.7357	1.4118–120.716	0.0114
STOX2						
Negative	1.00			1.00		
Positive	1.9418	1.1868–3.1336	0.0088	1.8507	1.0457–3.2264	0.0449

Univariate and multivariate analysis was calculated by means of Cox proportional hazard model. HR and 95% CI mean hazard ratio and 95% confidence intervals, respectively.

Function of STOX2 in oral squamous cell carcinoma cells

To further examine the effects of STOX2 in OSCC cells, we used siRNA to knockdown *STOX2* expression in HSC3 and HSC4 cells (Figure 4A) and observed resultant reduction in cell growth (Figure 4B). In addition, apoptosis and caspase-3 activities were increased in *STOX2*-knockdown cells (Figure 4C). Furthermore, knockdown of *STOX2* decreased the

ability of HSC3 and HSC4 cells to invade in a Boyden Chamber model (Figure 4D). Next, we analyzed the effect of STOX2 on OSCC cell tolerance to chemotherapeutic drugs using the MDR Assay Kit. This kit allows measurement of efflux of a fluorescent dye that binds to cell surface ABC transporters. Exposure to *STOX2* siRNA restored OSCC cell resistance to the anticancer drugs. Moreover, co-treatment with *STOX2* siRNA and paclitaxel, cisplatin, or 5-FU decreased MDR in HSC3 and HSC4 cells (Figure 4E).

Finally, we performed *STOX2* knockdown or upregulation treatment (Figure 5A). The growth of the HSC2 and SCC25 cells treated with *STOX2*

overexpression was restored compared with that of the cells treated with the control vector (Figure 5B). Moreover, apoptosis and caspase-3 activities were decreased in

A



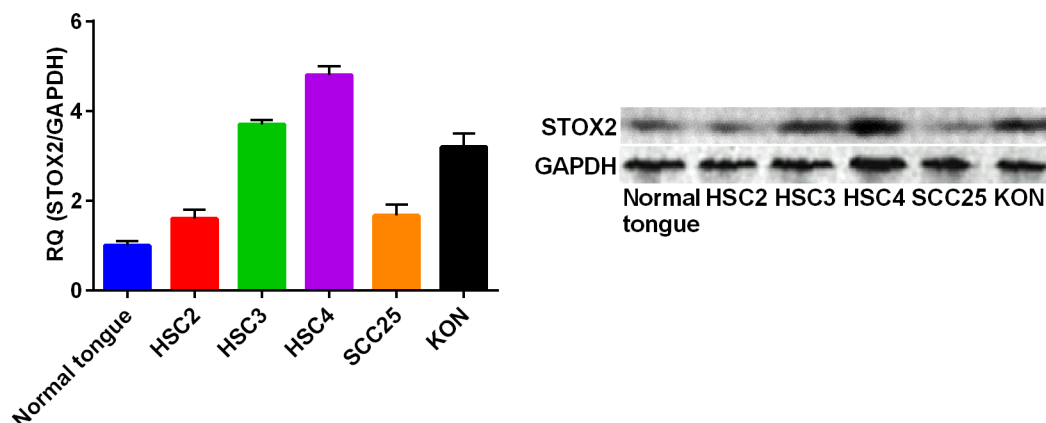

B



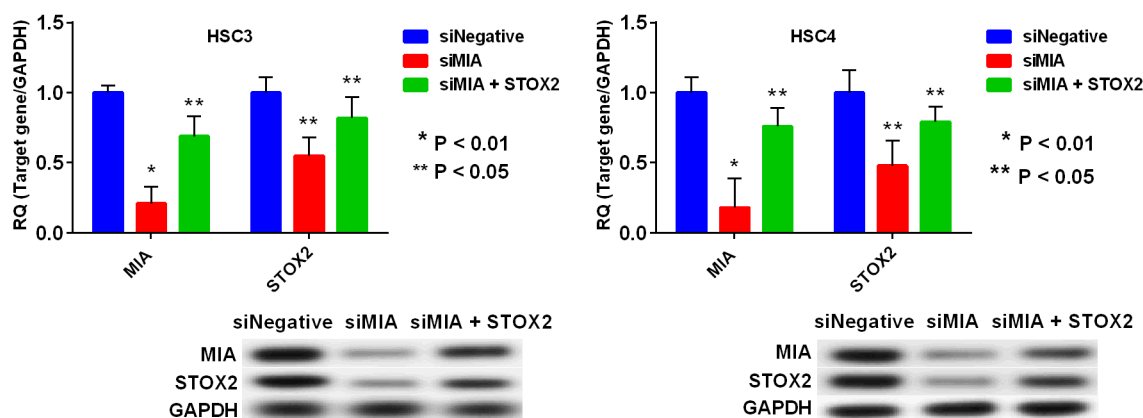

C



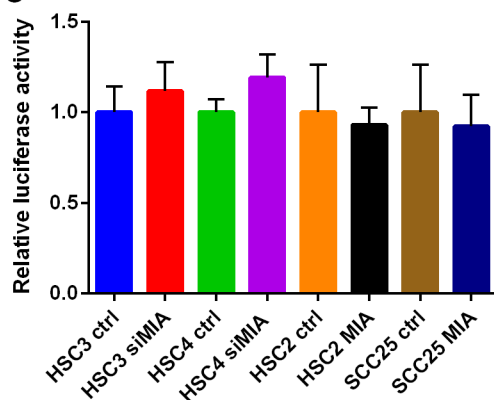

D

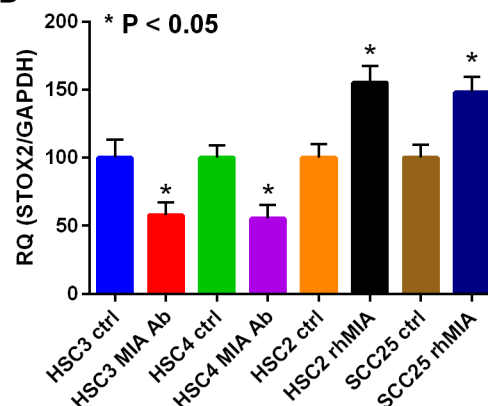

Figure 3: Expression and regulation of *STOX2* in OSCC cells. **A.** Expression levels of *STOX2* determined by realtime RT-PCR (left) and immunoblotting (right) in the OSCC cells. The GAPDH expression levels were used as internal controls for *STOX2*. **B.** Gene (left) and protein (right) expression levels of MIA and *STOX2* by treatment with MIA knockdown in HSC3 cells (top) and HSC4 cells (bottom). **C.** *STOX2* promoter activity was tested by luciferase reporter assay. **D.** Gene expression levels of *STOX2* by anti-MIA antibody or rhMIA treatment in OSCC cells. bar, standard deviation (SD). RQ; relative quantification.

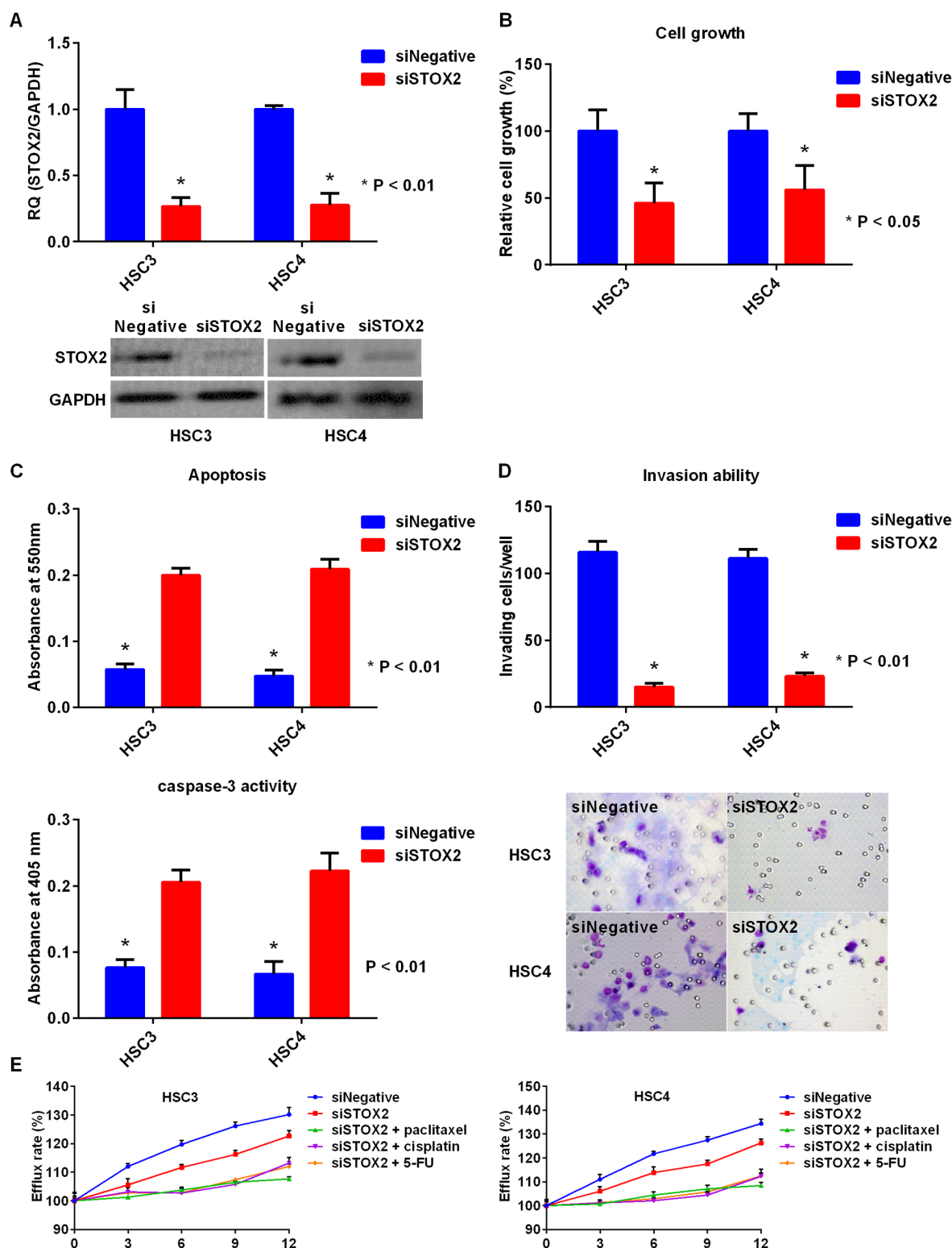

Figure 4: Effect of *STOX2* knockdown treatment in OSCC cells. A. Gene (top) and protein (bottom) expression of *STOX2* in OSCC cells by inhibition of *STOX2* mRNA expression. B. Effects of *STOX2* short interfering RNA (siRNA) treatment on cell growth in OSCC cells. C. The impact of *STOX2* siRNA on apoptosis (top) and activation of caspase-3 (bottom) in OSCC cells. D. Changes in invasive ability treated with *STOX2* knockdown in OSCC cells. E. Influence of anticancer drug resistance by treatment with *STOX2* siRNA and co-treatment with *STOX2* siRNA and paclitaxel, cisplatin, or 5-FU in HSC3 cells (left) and HSC4 cells (right). Error bar, standard deviation (SD). RQ; relative quantification.

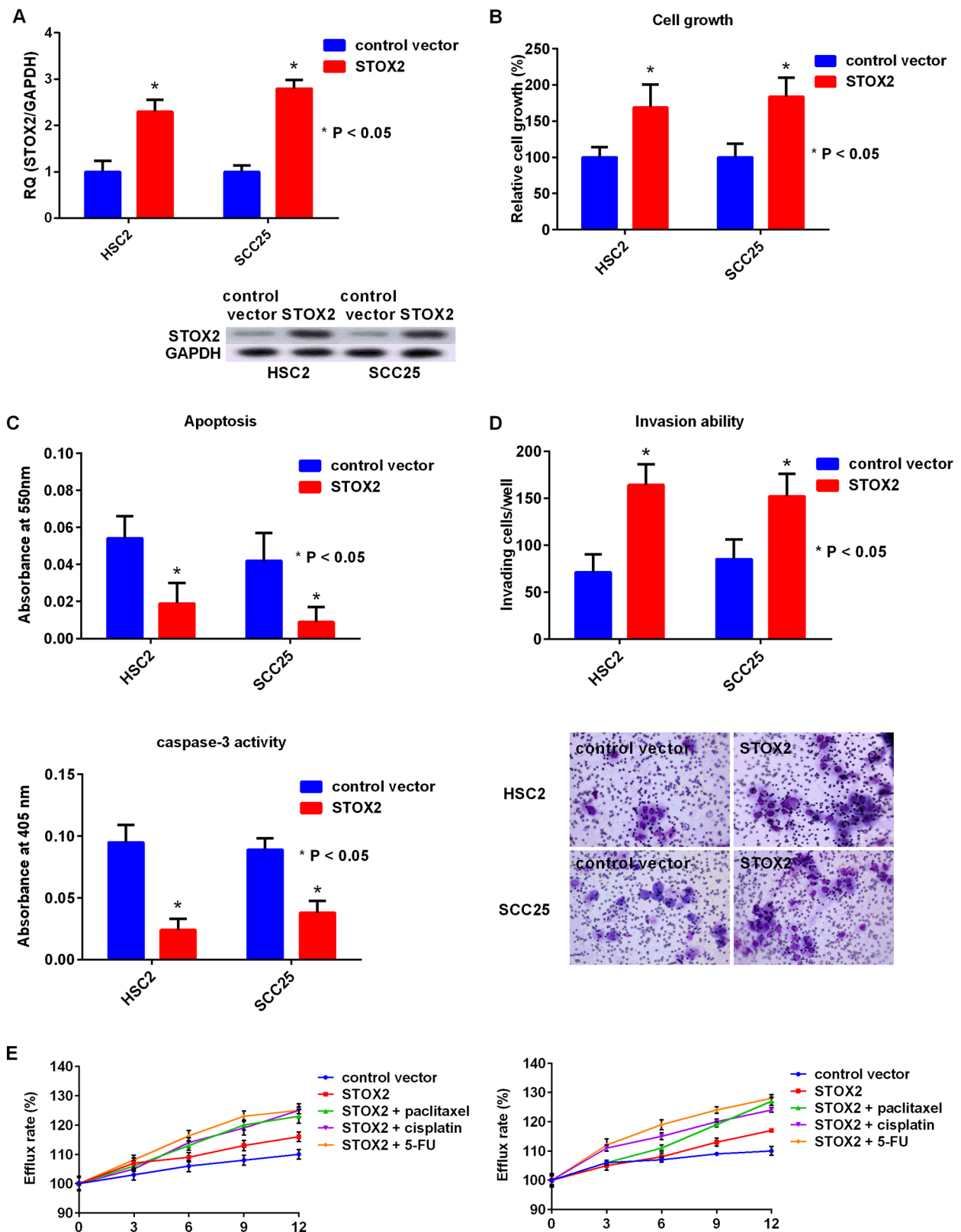

Figure 5: Effect of upregulation of *STOX2* in OSCC cells. A. Gene (top) and protein (bottom) expression of *STOX2* in OSCC cells by overexpression of *STOX2*. B–E. Effects of *STOX2* upregulation treatment on cell growth (B), apoptosis and activation of caspase-3 (C), invasive ability (D), and anticancer drug resistance (E) in OSCC cells. Error bar, standard deviation (SD). RQ; relative quantification.

cells with *STOX2* upregulation (Figure 5C). The number of invading OSCC cells upon *STOX2* overexpression was significantly higher than that of cells with control treatment (Figure 5D). Further, MDR was increased in OSCC cells with *STOX2* overexpression (Figure 5E). These results suggested that *STOX2* may elicit oncogenic functions in OSCC cells.

DISCUSSION

Members of the *MIA* gene family appear to perform several tumor-related functions. *MIA* reportedly enhances progression and metastasis of malignant melanoma, chondrosarcoma, glioma, gastric, pancreatic, and breast cancer, as well as OSCCs [8, 11-21, 26, 27]. Additionally, we previously reported that the *MIA*2-integrin $\alpha_4\beta_1$ pathway promotes invasion and dysregulation of the host immune system, suppressing OSCC apoptosis [28]. We also verified that TANGO promotes cell growth, invasion, angiogenesis, and lymphangiogenesis and confers resistance to apoptosis in OSCC [10]. Recent reports have revealed that *MIA* expression is induced by binding of SRY (sex-determining region Y)-box 10 (SOX10) to the *MIA* promoter region in malignant melanoma [26]. In OSCC, *MIA* is upregulated by intracellular HMGB1 and NFkB p65 and promotes tumor progression and nodal metastasis by inducing VEGF family-mediated upregulation of angiogenesis and lymphangiogenesis [16, 17]. Further, *MIA* possesses *p54^{nrB}* promoter activity by activating transcription factor Y box-binding protein 1 (YBX1) [29, 30]. *MIA* is a ligand for the cell surface receptors integrin $\alpha_4\beta_1$ and $\alpha_5\beta_1$ and also binds with fibronectin to inhibit cell-to-stromal adhesion [13–15]. However, the role of *MIA* in OSCC is still unclear.

Unraveling the downstream signaling pathways of *MIA* in cancer cells may inform development of efficacious anti-cancer strategies. Thus, we here investigated expression of *MIA* and the potential downstream partner *STOX2* in OSCC specimens. Immunoreactivity for *MIA* was correlated with nodal metastasis and poor prognosis of OSCC, findings consistent with our previous report [16, 17]. Moreover, we investigated whether *MIA* regulates *STOX2* expression.

Expression of *STOX2* was previously reported to be downregulated in term decidua cases with both pre-eclampsia and FGR [25]. However, the role of *STOX2* in malignancies is not known. We observed that *STOX2* expression is upregulated by *MIA* and promotes OSCC cell growth, invasion, resistance to anticancer drugs, and inhibits apoptosis. *STOX2* overexpression was also correlated with nodal metastasis, poor prognosis, and expression of *MIA* in OSCC. Smith *et al.* previously reported that in cDNA microarray analysis *STOX2* expression is associated with prognosis in colon cancer, and our results are largely consistent with their findings [31]. Conversely, CpG island hypermethylation of *STOX2*

promoter region reportedly reduces *STOX2* expression in colon adenoma and adenocarcinoma [32, 33]. However, methylation of *STOX2* was not observed in OSCC cells (data not shown). In this study, *MIA* was increased the expression of *STOX2* by paracrine manner. However, direct binding of *MIA* to *STOX2* promoter regions was not observed in OSCC cells. Nevertheless, it remains unknown whether *STOX2* is regulated by DNA methylation and other members of the *MIA* gene family. Further *in vitro/in vivo* analysis and large-scale clinicopathological investigations using OSCC and non-tumor oral mucosa will be required to define the methylation and promoter activity of *STOX2*.

Cancer stroma is essential for cancer cell invasion, metastasis, and anticancer therapy [34]. Although *STOX2* expression was observed in the stromal plasma cells surrounding OSCC, its significance remains unclear. Although most stromal cells can inhibit tumor cells, the stroma is altered by malignant transformation and may eventually promote growth, invasion, and metastasis of cancer cells [34]. Recently, Fujimoto *et al.* reported that immunoglobulin G4 (IgG4)-positive plasma cell infiltration in the stroma could contribute to favorable outcomes in lung SCC and adenocarcinoma [35]. Although cancer stromal *STOX2* may improve host anticancer immunity, further studies will be required to validate the role of *STOX2* in tumor stroma.

Paclitaxel, docetaxel, cisplatin, and 5-FU are usually used to treat OSCC [6]. However, MDR remains an important problem in cancer therapy. Molecular-targeted therapy with cetuximab, an anti-epidermal growth factor receptor-specific chimeric monoclonal antibody, has been also demonstrated to inhibit tumor growth, cancer cell invasion, angiogenesis, and metastasis, thereby improving overall survival in head and neck OSCC patients [36, 37]. However, the therapeutic efficacy of cetuximab in patients with OSCC remains controversial. Classical MDR is characterized by upregulation of ABC transporter genes, such as *ABCB1* and *ABCG2*, that transport anticancer agents out of the cell and confer tumor cell resistance to those drugs [5, 7, 38]. In this research, we confirmed that *STOX2* accelerates acquisition of MDR in OSCC. Further, co-treatment with *STOX2* knockdown and paclitaxel, cisplatin, or 5-FU decreased MDR. However, combination therapy with anticancer drugs is the most commonly applied therapeutic strategy for OSCC, and many other genes may be involved OSCC MDR. In addition, the relationship between activation of *STOX2* and other anticancer treatments, including radiation therapy, heavy ion radiotherapy, and hyperthermia, need to be investigated. Appropriate animal and *in vitro* models will be required for further investigations.

In conclusion, we determined that *STOX2* promotes cell growth, inhibits apoptosis, confers MDR, and contributes to nodal metastasis and poor survival. We also showed that *MIA* facilitates *STOX2* expression. To our

knowledge, these results are novel findings, and we here present the first detailed report on the oncogenic functions of STOX2. Our findings indicate that STOX2 may be a useful diagnostic and therapeutic target in OSCC. Further investigations into STOX2 may provide new insights into molecular tumor markers of OSCC. This may eventually improve the quality of life and overall survival of patients with the disease.

MATERIALS AND METHODS

Surgical specimens

Specimens collected from 202 patients with primary OSCC (135 men and 67 women; age range: 42–85 years; mean age: 67.8 years) were formalin-fixed and paraffin-embedded. We also analyzed expression of *MIA* and *STOX2* in 10 frozen samples of non-tumor oral mucosa (6 men and 4 women; age range, 29–46 years; mean: 36.8 years) and 25 samples of carcinoma *in situ* (CIS) (15 men and 10 women; age range, 58–68 years; mean: 64.2 years) and invasive OSCC (18 men and 7 women; age range, 55–72 years; mean: 65.6 years). The study was performed according to the Declaration of Helsinki, and was approved by the Medical Ethics Committee of Nara Medical University, Kashihara, Japan. All specimens were obtained from randomly selected patients at Nara Medical University Hospital, Kashihara, Japan, without preoperative therapy. Tumor staging was assessed according to the Union for International Cancer Control TNM classification system (seventh edition), and OSCC histological grade was classified according to the World Health Organization criteria. Medical records and prognostic follow-up data were obtained from the hospital's patient database. The follow-up period ranged from 329 to 1,764 days (mean: 1,179 days).

Immunohistochemistry

Consecutive 3-mm sections were cut from each specimen block. Immunohistochemical analysis was performed using the EnVision + Dual Link System (Dako, Carpinteria, CA, USA). Antigens were retrieved by microwaving in citrate buffer at 95°C for 45 min. After endogenous peroxidase blocking with 3% H₂O₂-methanol, anti-MIA antibody (R&D Systems, Minneapolis, MN, USA, clone 294203) specimen were stained with anti-STOX2 antibody (Santa Cruz Biotechnology, Santa Cruz, USA, clone T-20) diluted at 0.5 mg/ml, color-developed with diaminobenzidine (DAB) solution (Dako), and counterstained with Meyer's hematoxylin (Sigma-Aldrich, St. Louis, MO, USA). We categorized immunoreactivity into four grades based on AS [39]: Grade 0, AS of 0; Grade 1, AS of 2–4; Grade 2, AS of 5 or 6; and Grade 3, AS of 7 or 8. Patients with grades 2 and 3 immunoreactivity were considered immunologically positive, as previously

established [28]. The slides were examined by a pathologist (TS) blinded to the clinicopathological data.

Laser capture microdissection

Laser capture microdissection (LCM) was performed to selectively extract total RNA from OSCC specimens. Tissue sections (7-mm) were prepared from each paraffin block and stained with hematoxylin and eosin. Slides were transferred for microdissection using a Pix Cell II laser capture microscope (Arcturus, Mountain View, CA, USA) according to the manufacturer's instructions. Approximately 5,000 tumor cells were microdissected from each sample. Total RNA was extracted using TRIzol reagent (Invitrogen, Carlsbad, CA, USA).

Cell culture

The human OSCC cell lines HSC2, HSC3, HSC4, and KON were obtained from the Japanese Collection of Research Bioresources (JCRB) Cell Bank, Osaka, Japan, and SCC25 cells were purchased from the American Type Culture Collection (ATCC), Manassas, VA, USA. All cell lines were authenticated by JCRB and ATCC using short tandem repeat (STR) analysis. Total RNA from the normal tongue was purchased from Biochain (Newark, CA, USA) and used as a control. Cells were maintained in Dulbecco's modified Eagle's medium (DMEM; Wako Pure Chemical, Osaka, Japan) supplemented with 10% fetal bovine serum (Nichirei Biosciences, Tokyo, Japan) in 5% CO₂ in air at 37°C. Anti-MIA antibody (R&D Systems) was used for neutralizing MIA in cultured medium at 2 µL/mL concentration. Further, 20 mM of recombinant human MIA (rhMIA) (Abnova, Taipei, Taiwan) treatment was performed. Moreover, cells were treated with 10 nM paclitaxel (Wako Pure Chemical), cisplatin (Wako Pure Chemical), and 5-FU (Wako Pure Chemical).

RNA extraction and quantitative reverse-transcription polymerase chain reaction

Total RNA was extracted using a TRIzol reagent (Invitrogen), and total RNA (1 mg) was synthesized using a ReverTra Ace qPCR RT Kit (Toyobo, Osaka, Japan). Quantitative reverse-transcription polymerase chain reaction (qRT-PCR) was performed on a StepOnePlus Real-Time PCR System (Applied Biosystems, Foster City, CA, USA) using TaqMan Fast Universal PCR Master Mix (Applied Biosystems) and analyzed using the relative standard curve quantification method. The PCR conditions used were selected according to the manufacturer's instructions, and glyceraldehyde-3-phosphate dehydrogenase (*GAPDH*) mRNA was amplified as an internal control. TaqMan Gene Expression Assays of *STOX2* (identification number: Hs01391761_m1), *MIA*

(identification number: Hs00197954_m1), and *GAPDH* (identification number: Hs03929097_g1) were purchased from Applied Biosystems. All PCRs were performed in triplicate.

Immunoblotting

Whole-cell lysate was obtained using M-PER mammalian protein extraction reagent (Thermo Fisher Scientific, Rockford, IL, USA) according to the manufacturer's protocol, and 50 mg of the lysate was subjected to immunoblotting in 12.5% SDS-PAGE, followed by electrotransfer to polyvinylidene fluoride (PVDF) membranes (Thermo Fisher Scientific). The filters were incubated with MIA (R&D Systems, clone 294203) and *STOX2*-directed antibodies (Santa Cruz Biotechnology, clone T-20) and then with peroxidase-conjugated IgG (MBL, Nagoya, Japan). The immune complex was visualized by ECL Western blotting detection system (GE Healthcare, Amersham place, UK). Anti-*GAPDH* antibody (Santa Cruz Biotechnology, clone V-18) was used as an internal control.

Transient transfection

To inhibit endogenous gene expression, cells were treated with short interfering RNA (siRNA). Silencer Select RNAi for *MIA* (identification number: s228273) and *STOX2* (identification number: s32515) were purchased from Ambion (Austin, TX, USA). AllStars Negative Control siRNA (Qiagen) was used as a control. Further, *STOX2* cDNA was amplified by PCR and sub-cloned into pcDNA3.1 (Invitrogen). Twenty nanomoles of siRNA and *STOX2*-pcDNA3.1 were transfected with Lipofectamine 2000 (Invitrogen) according to the manufacturer's recommendations.

Cell growth, apoptosis, and anticancer resistance assays

Cells were seeded at density of 2,000 cells per well in 96-well tissue culture plates and incubated for 48 h at 37°C. Cell growth was assessed using a Cell Counting Kit-8 (Dojindo Laboratories, Kumamoto, Japan), and apoptotic cells were detected using the APOPercentage Apoptosis assay (Biocolor, Carrickfergus, County Antrim, UK). The MDR was monitored using MarkerGene Multiple Drug Resistance Microtiterplate Assay Kit (Marker Gene Technologies, Eugene, OR, USA). Absorbance at 405 nm (for the measurement of caspase-3 activity), 450 nm (for the measurement of cell growth), and 550 nm (for the measurement of apoptosis) were measured using a Multiskan GO Microplate Spectrophotometer (Thermo Fischer Scientific). We also confirmed activation of caspase-3 using CaspACE Assay system, Colorimetric (Promega, Madison, Wisconsin, USA), according to

the manufacturer's protocol. Furthermore, MDR was measured in a SpectraMax M2 multi detection microplate reader (Molecular Devices, Sunnyvale, CA, USA) at Em 504 nm and Ex 538 nm. All experiments were performed in triplicate.

Cell invasion assay

A modified Boyden chamber assay was performed using BD BioCoat cell culture inserts coated with Type IV Collagen (BD Biosciences, Bedford, MA, USA), as previously described. Briefly, cells were suspended in 500 ml of DMEM and placed in the insert. After incubation for 48 h at 37°C, the filters were dyed with a Diff-Quick staining kit (Siemens Healthcare Diagnostics, Newark, DE, USA), and the stained cells were counted in whole inserts at 100× magnification. Each experiment was repeated at least three times.

Luciferase reporter assay

The LightSwitch promoter reporter GoClone collection for *STOX2* and negative promoter vector were purchased from Active Motif (Carlsbad, CA, USA). Subsequently, cells were transfected with the reporter plasmid and negative siRNA, *MIA* siRNA, control vector, or *STOX2*-pcDNA3.1 using Lipofectamine 2000 (Invitrogen). All experiments were performed in triplicate. After 24 h, cells were harvested and luciferase activities were tested using the Dual-Luciferase Reporter System (Promega Corporation) according to the manufacturer's instructions.

Statistical analysis

Statistical analyses were performed using the χ^2 test, Fisher's exact test, one-way analysis of variance, Student's *t*-test, Welch's *t*-test, and simple regression analysis. Disease-free survival was analyzed using the Kaplan–Meier method, and the groups were compared using the log-rank test. Univariate and multivariate analyses were performed using the Cox proportional hazards model. All statistical analyses were conducted using JMP8 (SAS Institute, Cary, NC, USA).

ACKNOWLEDGMENTS

This work was supported in part by Grant-in-Aid for Scientific Research from Japan Society for the Promotion of Science, Japan.

CONFLICTS OF INTEREST

We declare that there is not any Financial Support or Relationships which may pose a conflict of interest in the contents of the submitted manuscript.

REFERENCES

- Torre LA, Bray F, Siegel RL, Ferlay J, Lortet-Tieulent J and Jemal A. Global cancer statistics, 2012. *CA Cancer J Clin.* 2015; 65:87-108.
- Siegel RL, Miller KD and Jemal A. Cancer statistics, 2015. *CA Cancer J Clin.* 2015; 65:5-29.
- Sasahira T, Kurihara M, Yamamoto K, Ueda N, Nakashima C, Matsushima S, Bhawal UK, Kirita T and Kuniyasu H. HuD promotes progression of oral squamous cell carcinoma. *Pathobiology.* 2014; 81:206-214.
- Sasahira T, Kirita T and Kuniyasu H. Update of molecular pathobiology in oral cancer: a review. *Int J Clin Oncol.* 2014; 19:431-436.
- Gottesman MM, Fojo T and Bates SE. Multidrug resistance in cancer: role of ATP-dependent transporters. *Nat Rev Cancer.* 2002; 2:48-58.
- Colevas AD. Chemotherapy options for patients with metastatic or recurrent squamous cell carcinoma of the head and neck. *J Clin Oncol.* 2006; 24:2644-2652.
- Warta R, Theile D, Mogler C, Herpel E, Grabe N, Lahrmann B, Plinkert PK, Herold-Mende C, Weiss J and Dyckhoff G. Association of drug transporter expression with mortality and progression-free survival in stage IV head and neck squamous cell carcinoma. *PLoS ONE.* 2014; 9:e108908.
- Bosserhoff AK, Moser M, Hein R, Landthaler M and Buettner R. In situ expression patterns of melanoma-inhibiting activity (MIA) in melanomas and breast cancers. *J Pathol.* 1999; 187:446-454.
- Bosserhoff AK, Moser M, Scholmerich J, Buettner R and Hellerbrand C. Specific expression and regulation of the new melanoma inhibitory activity-related gene MIA2 in hepatocytes. *J Biol Chem.* 2003; 278:15225-15231.
- Sasahira T, Kirita T, Yamamoto K, Ueda N, Kurihara M, Matsushima S, Bhawal UK, Bosserhoff AK and Kuniyasu H. Transport and Golgi organisation protein 1 is a novel tumour progressive factor in oral squamous cell carcinoma. *Eur J Cancer.* 2014; 50:2142-2151.
- Bosserhoff AK, Echtenacher B, Hein R and Buettner R. Functional role of melanoma inhibitory activity in regulating invasion and metastasis of malignant melanoma cells in vivo. *Melanoma Res.* 2001; 11:417-421.
- Schmidt J and Bosserhoff AK. Processing of MIA protein during melanoma cell migration. *Int J Cancer.* 2009; 125:1587-1594.
- Bosserhoff AK, Stoll R, Sleeman JP, Bataille F, Buettner R and Holak TA. Active detachment involves inhibition of cell-matrix contacts of malignant melanoma cells by secretion of melanoma inhibitory activity. *Lab Invest.* 2003; 83:1583-1594.
- Poser I, Tatzel J, Kuphal S and Bosserhoff AK. Functional role of MIA in melanocytes and early development of melanoma. *Oncogene.* 2004; 23:6115-6124.
- Bauer R, Humphries M, Fassler R, Winklmeier A, Craig SE and Bosserhoff AK. Regulation of integrin activity by MIA. *J Biol Chem.* 2006; 281:11669-11677.
- Sasahira T, Kirita T, Oue N, Bhawal UK, Yamamoto K, Fujii K, Ohmori H, Luo Y, Yasui W, Bosserhoff AK and Kuniyasu H. High mobility group box-1-inducible melanoma inhibitory activity is associated with nodal metastasis and lymphangiogenesis in oral squamous cell carcinoma. *Cancer Sci.* 2008; 99:1806-1812.
- Sasahira T, Kirita T, Kurihara M, Yamamoto K, Bhawal UK, Bosserhoff AK and Kuniyasu H. MIA-dependent angiogenesis and lymphangiogenesis are closely associated with progression, nodal metastasis and poor prognosis in tongue squamous cell carcinoma. *Eur J Cancer.* 2010; 46:2285-2294.
- Aung PP, Oue N, Mitani Y, Nakayama H, Yoshida K, Noguchi T, Bosserhoff AK and Yasui W. Systematic search for gastric cancer-specific genes based on SAGE data: melanoma inhibitory activity and matrix metalloproteinase-10 are novel prognostic factors in patients with gastric cancer. *Oncogene.* 2006; 25:2546-2557.
- El Fitori J, Kleeff J, Giese NA, Guweidhi A, Bosserhoff AK, Buchler MW and Friess H. Melanoma Inhibitory Activity (MIA) increases the invasiveness of pancreatic cancer cells. *Cancer Cell Int.* 2005; 5:3.
- Hau P, Ruemmele P, Kunz-Schughart LA, Doerfelt A, Hirschmann B, Lohmeier A, Koch H, Mueller A, Bogdahn U and Bosserhoff AK. Expression levels of melanoma inhibitory activity correlate with time to progression in patients with high-grade glioma. *Oncol Rep.* 2004; 12:1355-1364.
- Bosserhoff AK, Kondo S, Moser M, Dietz UH, Copeland NG, Gilbert DJ, Jenkins NA, Buettner R and Sandell LJ. Mouse CD-RAP/MIA gene: structure, chromosomal localization, and expression in cartilage and chondrosarcoma. *Dev Dyn.* 1997; 208:516-525.
- van Dijk M, Mulders J, Poutsma A, Konst AA, Lachmeijer AM, Dekker GA, Blankenstein MA and Oudejans CB. Maternal segregation of the Dutch preeclampsia locus at 10q22 with a new member of the winged helix gene family. *Nat Genet.* 2005; 37:514-519.
- Fedulov AV, Leme A, Yang Z, Dahl M, Lim R, Mariani TJ and Kobzik L. Pulmonary exposure to particles during pregnancy causes increased neonatal asthma susceptibility. *Am J Respir Cell Mol Biol.* 2008; 38:57-67.
- Thomas S, Thomas M, Wincker P, Babarit C, Xu P, Speer MC, Munnich A, Lyonnet S, Vekemans M and Etchevers HC. Human neural crest cells display molecular and phenotypic hallmarks of stem cells. *Hum Mol Genet.* 2008; 17:3411-3425.
- Fenstad MH, Johnson MP, Loset M, Mundal SB, Roten LT, Eide IP, Bjorge L, Sande RK, Johansson AK, Dyer TD, Forsmo S, Blangero J, Moses EK and Austgulen R. STOX2 but not STOX1 is differentially expressed in decidua from pre-eclamptic women: data from the Second

- Nord-Trondelag Health Study. *Mol Hum Reprod.* 2010; 16:960-968.
26. Graf SA, Busch C, Bosserhoff AK, Besch R and Berking C. SOX10 promotes melanoma cell invasion by regulating melanoma inhibitory activity. *J Invest Dermatol.* 2014; 134:2212-2220.
 27. Schmidt J, Riechers A, Stoll R, Amann T, Fink F, Spruss T, Gronwald W, Konig B, Hellerbrand C and Bosserhoff AK. Targeting melanoma metastasis and immunosuppression with a new mode of melanoma inhibitory activity (MIA) protein inhibition. *PLoS ONE.* 2012; 7:e37941.
 28. Kurihara M, Kirita T, Sasahira T, Ohmori H, Matsushima S, Yamamoto K, Bosserhoff AK and Kuniyasu H. Protumoral roles of melanoma inhibitory activity 2 in oral squamous cell carcinoma. *Br J Cancer.* 2013; 108:1460-1469.
 29. Schmid R, Meyer K, Spang R, Schitteck B and Bosserhoff AK. YBX1 is a modulator of MIA/CD-RAP-dependent chondrogenesis. *PLoS ONE.* 2013; 8:e82166.
 30. Schiffner S, Zimara N, Schmid R and Bosserhoff AK. p54nrb is a new regulator of progression of malignant melanoma. *Carcinogenesis.* 2011; 32:1176-1182.
 31. Smith JJ, Deane NG, Wu F, Merchant NB, Zhang B, Jiang A, Lu P, Johnson JC, Schmidt C, Bailey CE, Eschrich S, Kis C, Levy S, Washington MK, Heslin MJ, Coffey RJ, et al. Experimentally derived metastasis gene expression profile predicts recurrence and death in patients with colon cancer. *Gastroenterology.* 2010; 138:958-968.
 32. Yagi K, Takahashi H, Akagi K, Matsusaka K, Seto Y, Aburatani H, Nakajima A and Kaneda A. Intermediate methylation epigenotype and its correlation to KRAS mutation in conventional colorectal adenoma. *Am J Pathol.* 2012; 180:616-625.
 33. Takane K, Midorikawa Y, Yagi K, Sakai A, Aburatani H, Takayama T and Kaneda A. Aberrant promoter methylation of PPP1R3C and EFHD1 in plasma of colorectal cancer patients. *Cancer Med.* 2014; 3:1235-1245.
 34. Bremnes RM, Donnem T, Al-Saad S, Al-Shibli K, Andersen S, Sirera R, Camps C, Martinez I and Busund LT. The role of tumor stroma in cancer progression and prognosis: emphasis on carcinoma-associated fibroblasts and non-small cell lung cancer. *Journal of thoracic oncology.* 2011; 6:209-217.
 35. Fujimoto M, Yoshizawa A, Sumiyoshi S, Sonobe M, Kobayashi M, Koyanagi I, Aini W, Tsuruyama T, Date H and Haga H. Stromal plasma cells expressing immunoglobulin G4 subclass in non-small cell lung cancer. *Hum Pathol.* 2013; 44:1569-1576.
 36. Mak MP and William WN, Jr. Targeting the epidermal growth factor receptor for head and neck cancer chemoprevention. *Oral Oncol.* 2014; 50:918-923.
 37. Ang KK, Zhang Q, Rosenthal DI, Nguyen-Tan PF, Sherman EJ, Weber RS, Galvin JM, Bonner JA, Harris J, El-Naggar AK, Gillison ML, Jordan RC, Konski AA, Thorstad WL, Trotti A, Beitler JJ, et al. Randomized phase III trial of concurrent accelerated radiation plus cisplatin with or without cetuximab for stage III to IV head and neck carcinoma: RTOG 0522. *J Clin Oncol.* 2014; 32:2940-2950.
 38. Campa D, Muller P, Edler L, Knoefel L, Barale R, Heussel CP, Thomas M, Canzian F and Risch A. A comprehensive study of polymorphisms in ABCB1, ABCC2 and ABCG2 and lung cancer chemotherapy response and prognosis. *Int J Cancer.* 2012; 131:2920-2928.
 39. Allred DC, Harvey JM, Berardo M and Clark GM. Prognostic and predictive factors in breast cancer by immunohistochemical analysis. *Mod Pathol.* 1998; 11:155-168.