Research Paper

Comparison of Immuno-PET of CD138 and PET imaging with ⁶⁴CuCl₂ and ¹⁸F-FDG in a preclinical syngeneic model of multiple myeloma

Clément Bailly^{1,2,*}, Sébastien Gouard^{2,*}, Marie Lacombe^{1,3}, Patricia Remaud-Le Saëc², Benjamin Chalopin², Mickaël Bourgeois^{1,2,4}, Nicolas Chouin^{2,5}, Raphaël Tripier⁶, Zakaria Halime⁶, Ferid Haddad⁴, Alain Faivre-Chauvet^{1,2}, Françoise Kraeber-Bodéré^{1,2,3}, Michel Chérel^{2,3,4,*} and Caroline Bodet-Milin^{1,2,*}

Correspondence to: Michel Chérel, email: Michel.Cherel@univ-nantes.fr

Keywords: multiple myeloma; immuno-PET; copper-64; murine CD138; syngeneic model

Received: May 07, 2017 Accepted: November 10, 2017 Published: January 03, 2018

Copyright: Bailly et al. This is an open-access article distributed under the terms of the Creative Commons Attribution License 3.0 (CC BY 3.0), which permits unrestricted use, distribution, and reproduction in any medium, provided the original author and source are credited.

ABSTRACT

Purpose: Although recent data from the literature suggest that PET imaging with [18]-Fluorodeoxyglucose (18F-FDG) is a promising technique in multiple myeloma (MM), the development of other radiopharmaceuticals seems relevant. CD138 is currently used as a standard marker in many laboratories for the identification and purification of myeloma cells, and could be used in phenotype tumor imaging. In this study, we evaluated a ⁶⁴Cu-labeled anti-CD138 murine antibody (⁶⁴Cu-TE2A-9E7.4) and a metabolic tracer (⁶⁴CuCl₂) for PET imaging in a MM syngeneic mouse model.

Experimental Design and Results: ⁶⁴Cu-TE2A-9E7.4 antibody and ⁶⁴CuCl2 were evaluated via PET imaging and biodistribution studies in C57BL / KaLwRij mice bearing either 5T33-MM subcutaneous tumors or bone lesions. These results were compared to 18F-FDG-PET imaging. Autoradiography and histology of representative tumors were secondly conducted. In biodistribution and PET studies, ⁶⁴Cu-TE2A-9E7.4 displayed good tumor uptake of subcutaneous and intra-medullary lesions, greater than that demonstrated with ¹⁸F-FDG-PET. In control experiments, only low-level, non-specific uptake of ⁶⁴Cu-labeled isotype IgG was observed in tumors. Similarly, low activity concentrations of ⁶⁴CuCl₂ were accumulated in MM lesions. Histopathologic analysis of the immuno-PET-positive lesions revealed the presence of plasma cell infiltrates within the bone marrow.

Conclusions: ⁶⁴Cu-labeled anti-CD138 antibody can detect subcutaneous MM tumors and bone marrow lesions with high sensitivity, outperforming ¹⁸F-FDG-PET and ⁶⁴CuCl₂ in this preclinical model. These data support ⁶⁴Cu-anti-CD138 antibody as a specific and promising new imaging radiopharmaceutical agent in MM.

¹Nuclear Medicine Department, University Hospital, Nantes, France

²Nantes-Angers Cancer Research Center CRCINA, University of Nantes, INSERM UMR1232, CNRS-ERL6001, Nantes, France

³Nuclear Medicine Department, ICO-René Gauducheau Cancer Center, Saint-Herblain, France

⁴Groupement d'Intérêt Public ARRONAX, Saint-Herblain, France

⁵AMaROC, Oniris, Ecole Nationale Vétérinaire, Agroalimentaire et de l'Alimentation de Nantes-Atlantique, Nantes, France

⁶CNRS-UMR6521, University of Bretagne Occidentale, Brest, France

^{*}These authors contributed equally to this work

INTRODUCTION

Multiple myeloma (MM) is a hematological neoplasm characterized by the clonal proliferation of malignant plasma cells in the bone marrow [1]. It is a rare disease that accounts for approximately 15% of hematological malignancies and results in a diffuse infiltration of the bone marrow, focal bone lesions and extra-medullary lesions. Over the past two decades, advances have been made with regard to the diagnosis, staging, treatment and imaging of MM [1, 2]. Magnetic resonance imaging (MRI) is currently recommended as the most effective imaging for MM at diagnosis [2]. Positron emission tomography (PET) combined with computed tomography using [18] Fluorodeoxyglucose (18F-FDG) is still being evaluated for initial staging and therapeutic monitoring in this pathology and its place needs to be validated [3, 4]. However, ¹⁸F-FDG being a non-tumor-specific metabolic tracer, development of phenotype tumor PET imaging is an attractive novel option to improve tumor characterization by targeting biomarkers expressed by neoplasm's cells [5]. The combination of PET with monoclonal antibodies (mAbs), combining the high sensitivity and resolution of a PET camera with the specificity of a mAb allows the production of a specific imaging, called immuno-PET [6]. In MM, among the targeted antigens, CD138 or syndecan-1 is a cell surface proteoglycan that plays an important role in regulating cell signaling [7]. It is expressed by viable MM cells in the bone marrow and peripheral blood as well as differentiated plasma cells [8] and is currently used as a standard marker in many laboratories for the identification and purification of myeloma cells. CD138 PET imaging may thus specifically image MM lesions. Moreover, Phase I-II studies have been initiated with an antiCD138mAb [9, 10] and stronger response might be obtained by conjugating antiCD138mAb with radioisotopes, as previously demonstrated with radiolabeled antiCD20mAb in lymphoma [11]. Besides, based on the evidence that the human copper transporter 1 (CTR1) is overexpressed in neoplastic tissues, 64CuCl, has been reported as a promising PET probe for imaging a variety of cancers such as prostate cancer and melanoma [12-14].

Here, we report preclinical PET imaging of CD138 in a subcutaneous and bone marrow disseminated mouse model of orthotopic syngeneic MM (C57BL / KaLwRij and 5T33 cells) using Copper-64 labeled mCD138-specific 9E7.4 antibody (64Cu-TE2A-9E7.4) compared to 18F-FDG-PET, bioluminescence imaging and 64CuCl₂ imaging both as a control of potential copper release by the chelator agent and as a molecular imaging probe.

RESULTS

Ex vivo biodistribution experiments

Ex vivo biodistribution results are presented in Figure 1. On the study conducted 24h after administration of

⁶⁴Cu-TE2A-9E7.4 (Figure 1A and 1B) in a subcutaneous model of MM, the highest accumulation was observed in tumors compared to all other samples collected (12.82 \pm 6.09% injected dose per gram [%ID/g] at 24h post injection (PI)) with high tumor-to-blood ratios (4.08 \pm 1.9 at 24 h PI). 64Cu-TE2A-9E7.4 displayed rapid blood clearance as determined by the radioactivity remaining in the blood at 24 h PI $(3.47 \pm 1.28\% \text{ ID/g})$. The radioimmunoconjugate also showed low muscle uptake of $0.49 \pm 0.03\%$ ID/g at 24 h PI. Relative high uptakes of 64Cu-TE2A-9E7.4 was found in several normal organs such as liver $(9.04 \pm 0.36\%)$ ID/g at 24 h PI) and spleen (6.46 \pm 2.99% ID/g at 24 h PI). All other organs displayed activity concentrations of 5%ID/g or less at 24 h PI. As a control of specificity of the ⁶⁴Cu-TE2A-9E7.4, biodistribution experiments at 24 h PI of ⁶⁴Cu-TE2A-IgG2ak Isotype was performed (Figure 1C and 1D). It showed persistent high activity in the blood (9.26 \pm 0.75%ID/g at 24 h PI) and relative high uptakes in several normal organs including tumors (6.53 \pm 1.14%ID/g at 24 h PI) resulting in very poor tumor-to-blood ratios (0.71 \pm 0.15 at 24 h PI).

Biodistribution of 64 CuCl $_2$ was determined at 2 h and 24 h after injection (Figure 1E and 1F). 64 CuCl $_2$ displayed rapid yet modest accumulation in the tumors (7.47 \pm 2.52% ID/g at 2 h PI) which slightly decreased over time (2.87 \pm 0.32% ID/g at 24h PI). 64 CuCl $_2$ showed significant blood clearance from 2 h PI (3.9 \pm 0.28% ID/g) to 24h PI (1.43 \pm 0.29% ID/g), resulting in stable tumor-to-blood ratios (1.88 \pm 0.59 at 2 h PI and 2.05 \pm 0.34 at 24h PI). Relative high uptakes of 64 CuCl $_2$ was observed in nontarget organs such as liver, kidney, lung, gut and stomach. Except for the liver (19.45 \pm 2.47%ID/g at 2h PI; 13.48 \pm 1.13% ID/g at 24 h PI) and kidney (24.40 \pm 2.12%ID/g at 2h PI; 9.73 \pm 0.76% ID/g at 24h PI), these high uptakes clearly decreased at 24 h PI.

PET imaging of subcutaneous tumor

PET imaging experiments (Figure 2) confirmed biodistribution observations and helped to visualize *in vivo* distributions of ⁶⁴Cu-TE2A-9E7.4 and ⁶⁴CuCl₂ over time. Data plotted in Figure 2E were consistent with the biodistribution data (Figure 1). For ⁶⁴Cu-TE2A-9E7.4, PET images illustrated the progressive selective targeting of SC tumors (and lymph node for Mouse 2), which increased from 2 h PI to 24 h PI while a concomitant decrease in blood and bone (predominant on the last lumbar vertebrae, the sacroiliac, coxo-femoral joints and knees) activity was observed (Figures 2A and 2B). Intense liver uptake and moderate to intense digestive uptake were also visible at 2 h PI, which decreased at 24 h PI.

On PET images obtained after ⁶⁴CuCl₂ injection, SC tumors were clearly visible at both times yet with modest accumulation (Figures 2C and 2D). Moreover radioactivity and contrast decreased between 2 h and 24 h PI. High liver, kidney and intestines uptakes were observed at all the time points.

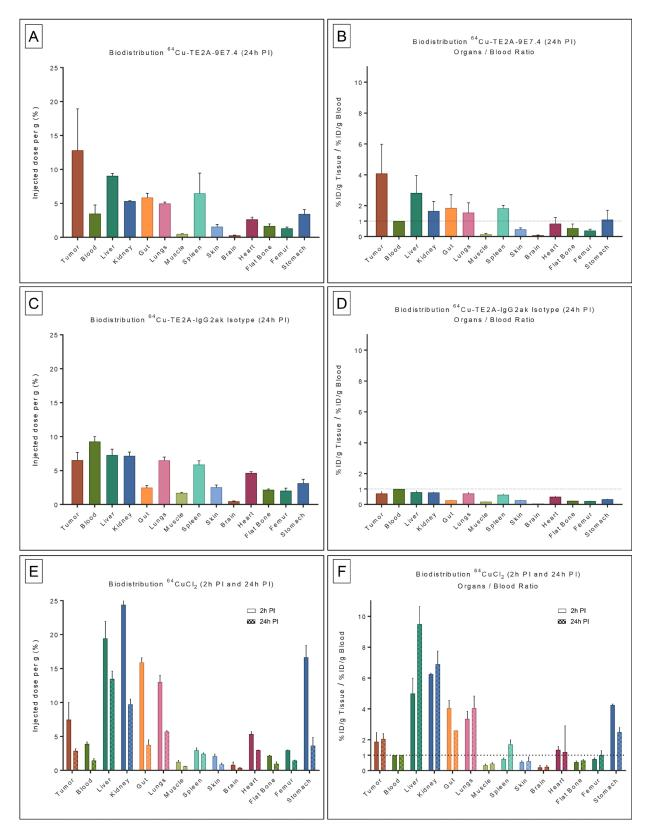

Figure 1: Biodistribution results and organ-to-blood ratios of 64 Cu-TE2A-9E7.4, 64 Cu-TE2A-IgG2a k Isotype and 64 CuCl2 in tumor-bearing mice. *Ex vivo* biodistribution results (A) and organ-to-blood ratios (B) of 64 Cu-TE2A-9E7.4 at 24 h post-injection (PI), in the subcutaneous tumor model (n = 3). *Ex vivo* biodistribution results (C) and organ-to-blood ratios (D) of 64 Cu-TE2A-IgG2a k Isotype at 24 h PI (n = 3). *Ex vivo* biodistribution results (E) and organ-to-blood ratios (F) of 64 CuCl₂ at 2 h and 24 h PI (n = 3) for each group). Values are expressed in percentage of the injected radioactive dose per gram of tissue (64 ID/g) and presented as mean +/- SD.

Comparison between quantification analysis of PET images obtained after 24 h PI of 64 Cu-TE2A-9E7.4 and 64 CuCl₂ showed net higher uptake in tumors for the first probe (9.5 ± 4.5 vs 2.32 ± 0.45 respectively for 64 Cu-TE2A-9E7.4 and 64 CuCl₂ at 24 h PI; p = 0.0286; nonparametric test) (Figure 2E).

Digital autoradiography

Digital autoradiography acquisitions were performed on SC tumors of Mice 1 and 7, respectively imaged with $^{64}\text{Cu-TE2A-9E7.4}$ and $^{64}\text{CuCl}_2$ (Figure 3). Firstly, tumor section obtained with $^{64}\text{Cu-TE2A-9E7.4}$ revealed a high heterogeneity in the distribution of the vector. Secondly, measurement of counts/mm² found a significant difference (583.3 \pm 54.3 vs 3277 \pm 316.6 respectively for $^{64}\text{CuCl}_2$ and $^{64}\text{Cu-TE2A-9E7.4}$; p=0.0008; non-parametric test) between $^{64}\text{CuCl}_2$ and $^{64}\text{Cu-TE2A-9E7.4}$ signals reflecting the observed excellent uptake.

PET imaging of disseminated disease

To establish a model of disseminated disease, mice were injected intravenously and the distribution was serially assessed using bioluminescence. Mice injected IV developed lesions in the skull, spine, sacrum and members (Supplementary Table 1).

The conventional ¹⁸F-FDG-PET images were performed 1h PI and showed typical ¹⁸F-FDG distribution in brain, heart, muscles and intestines (Figure 4B). Except for skull lesions, the uptake correlated with the bioluminescence images for all lesions yet with limited uptake in the tumors (Figure 4, Figure 5 and Supplementary Table 1).

PET imaging with ⁶⁴Cu-TE2A-9E7.4 was performed 2h and 24h PI. Besides the physiological uptakes also observed in the SC model, bone and lymph node metastases were easily distinguished with excellent tumorto-background ratios. Supplementary Table 1 shows the

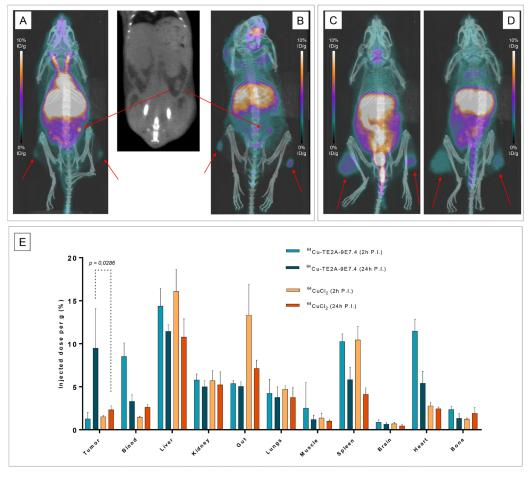

Figure 2: PET imaging and quantification with ⁶⁴Cu-TE2A-9E7.4 and ⁶⁴CuCl2 in tumor-bearing mice. Maximum intensity projections of PET and CT imaging at 2 h post-injection (PI) (A) and at 24 h PI (B) of Mouse 2 showing uptakes in both subcutaneous tumors and of an iliac lymph node (Tumors are indicated by arrows). Maximum intensity projections of PET and CT imaging with ⁶⁴CuCl₂ at 2 h PI (C) and at 24 h PI (D) of Mouse 8 showing uptakes in both subcutaneous tumors. PET quantification of tumors and majors organs at 2 h and 24 h PI (E) of ⁶⁴Cu-TE2A-9E7.4 and ⁶⁴CuCl₂ (n = 3 for each group). Values are expressed in percentage of the injected radioactive dose per gram of tissue (%ID/g) and presented as mean +/- SD. Comparison between quantification analysis of PET images obtained after 24 h PI of ⁶⁴Cu-TE2A-9E7.4 and ⁶⁴CuCl₂ showed net higher uptake in tumors for the first probe (9.5 ± 4.5 vs 2.32 ± 0.45 respectively for ⁶⁴Cu-TE2A-9E7.4 and ⁶⁴CuCl₃ at 24 h PI; p = 0.0286; non-parametric test).

lesion territories for each imaging method. Imaging with ⁶⁴Cu-TE2A-9E7.4 was able to detect all the lesions and lymph nodes observed with bioluminescence imaging except for the skull lesions of Mice 13, 14 and 15 and was also able to detect skull infringement of the Mouse 16 (Figure 4), undistinguishable on ¹⁸F-FDG-PET images. Higher contrast was observed at 24h PI compared to the images realized at 2 h PI.

PET imaging with ⁶⁴CuCl₂ was performed 2h and 24 h PI. Similarly to PET imaging in the SC tumor-bearing mice, high liver and kidney uptakes were also observed at all time points. For Mouse 18, skull infiltration was clearly visible at 2 h and 24 h PI yet with lesser contrast than on ¹⁸F-FDG-PET images (Figure 6). Besides, no tumor was individualized in Mouse 19 (Figure 7).

Histology

The SC 5T33-Luc(+) tumors of Mice 1 and 7 and both femurs of Mouse 13 were collected for morphological

analysis. Analysis of SC tumors showed numerous large and atypical plasma cells. Figure 5 presented the morphological analysis of the femurs of Mouse 13. A rich normal bone marrow was observed in the femur considered as negative on the PET images with ⁶⁴Cu-TE2A-9E7.4. The femur considered as positive on PET images with ⁶⁴Cu-TE2A-9E7.4 showed a substantially normal bone marrow surrounded by two cellular infiltrates with morphologies and characteristics similar to SC tumor's analysis.

DISCUSSION

Benefiting of major technological advances, molecular characterization of tumors has helped highlight biomarkers, useful in identifying cancer cells and understanding the variability of response to therapeutic agents. These biomarkers can also be used as targets and have thus enabled the development of more specific targeted therapies [15]. In medical practice,

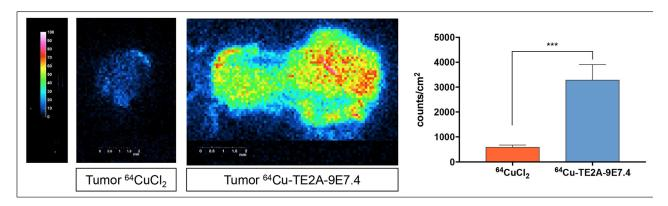

Figure 3: Digital autoradiography acquisitions performed on subcutaneous tumors of Mice 1 and 7, respectively imaged with ⁶⁴Cu-TE2A-9E7.4 and ⁶⁴CuCl2. Measurement of counts/mm² found a significant difference (non-parametric test) between ⁶⁴CuCl, and ⁶⁴Cu-TE2A-9E7.4 signals.

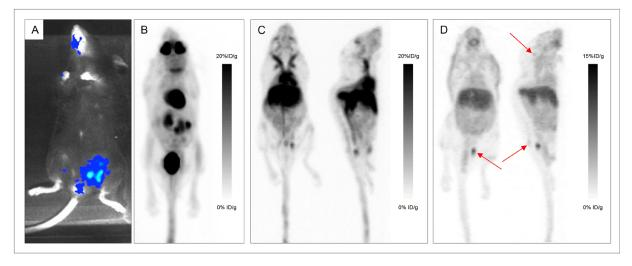

Figure 4: Various explorations conducted in Mouse 14. Bioluminescence imaging (**A**), maximum intensity projections of ¹⁸F-FDG-PET and CT imaging (**B**), maximum intensity projections of PET and CT imaging with ⁶⁴Cu-TE2A-9E7.4 at 2h post-injection (PI) (**C**) and 24 h PI (**D**) showing uptakes in the skull, sacrum and left iliac wing (Tumors are indicated by arrows).

the identification of these biomarkers slowly but surely becomes a prerequisite before any treatment decision, leading to the concept of personalized medicine. Immuno-PET perfectly fits with this approach. Indeed, mAbs labeled with radionuclides represent promising probes for theranostic approaches, offering a non-invasive solution to assess *in vivo* target expression and distribution and to obtain reliable diagnostic, prognostic and therapeutic information [6]. MM appears to be a good candidate for this type of imaging. Although recent data from the literature suggest that ¹⁸F-FDG-PET is a promising technique for the assessment of MM with a strong

prognostic value at diagnosis, developing a more specific radiopharmaceutical for this pathology seems relevant [16]. Besides, based on the evidence that copper is known to be critical for cell proliferation, angiogenesis, and tumor growth [17], and that increased copper ions were detected in cancer tissues [18], ⁶⁴CuCl₂ has been reported as a promising PET probe for imaging a variety of cancers [12–14, 19–22]. Interestingly, MM might again be a good candidate as a copper-chelator, ATN-224, was shown to induce programmed cell death in multiple myeloma cells emphasizing the essential role of the Copper ion in this pathology [23]. Our study demonstrates for the first time

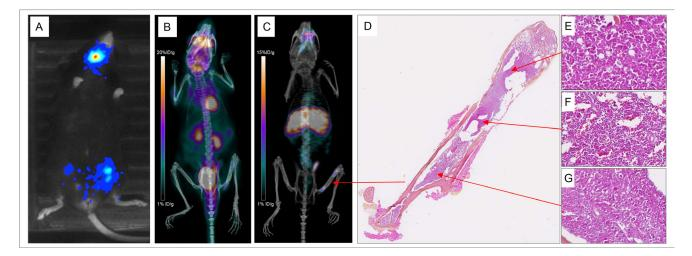

Figure 5: Various explorations conducted in Mouse 13. Bioluminescence imaging (**A**), maximum intensity projections of ¹⁸F-FDG-PET and CT (**B**), maximum intensity projections of PET and CT imaging with ⁶⁴Cu-TE2A-9E7.4 at 24 h post-injection (**C**) and histological analysis of the left femur stained with hematoxylin-Phoxine-Safran (**D**) showing a substantially normal bone marrow (**F**) surrounded by two plasma cell infiltrates (**E** and **G**).

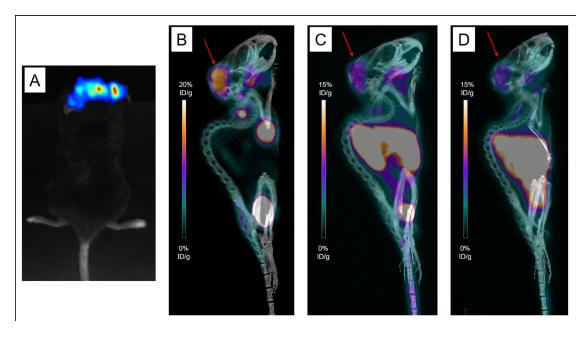

Figure 6: Various explorations conducted in Mouse 18. Bioluminescence imaging (**A**), maximum intensity projections of ¹⁸F-FDG-PET and CT imaging (**B**), maximum intensity projections of PET and CT imaging with ⁶⁴CuCl₂ at 2h post-injection (PI) (**C**) and 24 h PI (**D**) showing uptakes in the skull (Tumors are indicated by arrows).

the efficiency of anti-CD138 immuno-PET and ⁶⁴CuCl₂ to detect MM lesions in a preclinical model.

The present work demonstrated the high targetedtumor uptake of ⁶⁴Cu-TE2A-9E7.4 in MM tumor-bearing mice. Based on our experience with the B-B4 mAb [24, 25], our group had developed this rat anti-mouse syndecan mAb (9E7.4, IgG2a κ isotype) that specifically recognizes the extracellular domain of mouse syndecan-1 [26]. This study showed that ⁶⁴Cu-TE2A-9E7.4 binds effectively to CD138 tumors and allows MM imaging in a syngeneic mouse model with high contrast. Moreover, specificity of the observed in vivo tumor uptake was validated by the 64Cu-TE2A-IgG2ak Isotype control antibody biodistributions. With this latter, relative low tumor uptake, poor tumorto-blood ratio and uniform distribution were observed likely due to the non-specific enhanced permeability and retention effect (EPR) [27, 28]. The biodistribution data with ⁶⁴Cu-TE2A-9E7.4, in general, agreed well with the small animal PET quantification results and showed, as it is typical for radioimmunoconjugates, that the optimal time point for high-contrast imaging of tumors with 64Cu-TE2A-9E7.4 appears better at 24 h than 2 h PI. This corresponded to the time necessary for the distribution of the antibody to the targeted tissues and clearance of non-targeted tissues allowing for a satisfactory contrast. At 24 h PI, relative high uptakes of 64Cu-TE2A-9E7.4 was still found in several normal organs such as liver, spleen, kidneys and the digestive tract. These could be attributed (i) to hepatobiliary clearance of the radiotracer and its associated immune-complexes, (ii) the endogenous expression of CD138 by the microvilli of the basal membranes of hepatocytes and/or (iii) potential in vivo trans-chelation of ⁶⁴Cu from TE2A by hepatic enzymes even if TE2A has previously demonstrated high in vivo kinetic stability as a chelator for ⁶⁴Cu²⁺ ion. This liver uptake could greatly hamper the interpretation of PET images with 64Cu-TE2A- 9E7.4 yet hepatic involvement is rare in multiple myeloma. In spite of this background distribution, 64Cu-TE2A-9E7.4 achieved higher resolutions' contrasts than ¹⁸F-FDG-PET. Indeed, despite precautions taken in terms of anesthesia and warming to reduce cellular metabolism [29], ¹⁸F-FDG-PET showed significantly more non-specific bindings and persistence of a high background noise explained by residual metabolic radioactivity. This good performance is particularly emphasized by the results of the disseminated model. Indeed, in the literature, the widespread use of subcutaneous xenograft models usually allows for easy assessment of tumor burden. An important drawback to the use of syngeneic and orthotopic tumor model would be the signal observed from organs of clearance such as the liver and kidneys that may conceal disseminated tumors. Moreover, the use of a syngeneic model provides access to the true distribution of the vector, whether it is linked to the epitopic mapping on the whole animal or to the fixation due to the Fc fragment. Yet, in the present work, as shown in Figure 5, 64Cu-TE2A-9E7.4 images showed excellent tumor contrast for disseminated lesions' detection. These data support ⁶⁴Cu-anti-CD138 antibody as a promising imaging tool. As previously stated, CD138 is expressed at high levels in MM tumors and is a key regulator in the disease [7]. High levels of CD138 in patient serum are associated with poor prognosis in MM disease progression [30]. In the past several years, our group has proven anti-CD138 radioimmunotherapy (RIT) and α RIT to be effective in an immuno-competent preclinical MM model [24, 31]. Moreover, Phase I-II studies have been initiated with an antiCD138 mAb [9, 10]. Thus, a specific radiotracer targeting CD138 may have advantages for visualizing and monitoring the disease or as a companion diagnostic imaging tool available for selecting patients and predicting or monitoring response to CD138-targeted therapies.

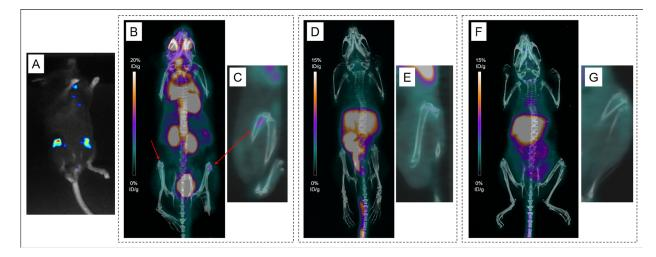

Figure 7: Various explorations conducted in Mouse 19. Bioluminescence imaging (**A**) and maximum intensity projections of ¹⁸F-FDG-PET and CT imaging (**B**), showing uptakes in both femurs (Tumors are indicated by arrows). No significative uptake seen on maximum intensity projections of PET and CT imaging with ⁶⁴CuCl₂ at 2 h post-injection (PI) (**D**) and 24 h PI (**F**). Representative sagittal images of the left femur on PET imaging (**C**, **E**, **G**).

In our work, 64Cu was chosen among the positronemitting radioelements compatible with the biodistribution of a complete mAb. On the one hand, for its intrinsic resolution, better than Iodine-124, and on the other hand, with regard to biological behaviors and distributions of free dissociated radionuclides. Indeed, even if Zirconium-89 is a good candidate for labeled antibodies [32], uncomplexed Zirconium-89 localizes in the bone and could potentially represent a problem in the case of MM phenotypic imaging [33]. Moreover, several previous studies that have examined the use of antibodies coupled to ⁶⁴Cu for PET with success [13, 19, 34]. Nevertheless, the main difficulty of this radionuclide is the need for stable chelation for binding the radioisotope to the carrier biomolecule [20, 35]. Biological media are in fact rich in metal cations, chelating proteins and reducing enzymes, competing with the chelator and causing dissociation of the complex copper-chelator. Futhermore, the relatively high tumor uptake of 64Cu in different types of human tumor tissue implies that use of unstable 64Cu-labeled PET tracers may result in non-specific tumor uptake [20]. Thus, in a recent study, Roosenburg et al have shown that depending on the type of chelator used for coupling the antibody with ⁶⁴Cu, biodistribution profiles were not the same [34]. Strong absorption by the liver and other organs such as the intestines were reported because of the low in vivo stability of the various chelators. In our study, a DOTA derivative, TE2A was used as a chelating agent [36]. Its macrocyclic structure seems more suitable to the *in vivo* stabilization of copper. In this study, ⁶⁴CuCl₂ imaging was thus initially performed as a control of this potential copper release by the chelating agent.

Moreover, it has been recently demonstrated that ⁶⁴Cu in its ionic form can directly be used as a probe for PET imaging of various types of cancers [13]. This study is the first report, to our knowledge, which explores the potential of ⁶⁴CuCl₂ for imaging in MM. The results of the biodistribution and PET quantification studies revealed significant uptake of ⁶⁴CuCl₂ in MM tumors. ⁶⁴CuCl₂ displayed rapid accumulation in the SC MM tumors which slightly decreased over time. ⁶⁴CuCl, has previously been reported to accumulate in various mouse models of cancers such as melanoma, colorectal cancer, prostate cancer, with heterogeneous uptake values or kinetics [12– 14, 19–22]. Tumor uptake of ⁶⁴CuCl, is indeed expected to be variable based on the profile of various copper transporters, chaperons, and copper binding molecules and not simply depending on the expression level of hCtr1, supported by the findings from other investigators [14, 20]. With an uptake of $7.47 \pm 2.52\%ID/g$ at 2h PI, the performance of ⁶⁴CuCl₂ in our study looks similar to experiments in the mouse melanoma xenografts reported previously [12, 37]. Relative high uptake of ⁶⁴CuCl₂ was also observed in non-target organs such as liver, kidney, lung, gut and stomach. These results are in agreement with precedent findings of the literature [13]. Nevertheless, the performance of ⁶⁴CuCl₂ in the disseminated model finally showed its greatest limitation as it might not be suitable for detection of disseminated metastases. Indeed, even though most tissues (such as bones and brain) showed relatively low uptake of 64CuCl₂, tumor-to-blood ratios and thus contrast remained poor with lower performances than ¹⁸F-FDG-PET. Thereby, albeit exploring copper metabolism as an imaging biomarker in MM seemed attractive, 64CuCl₂ can't directly be used as an effective probe for non-invasive visualization of tumors. All the opposite of ⁶⁴Cu-TE2A-9E7.4. To further investigate the uptake of ⁶⁴CuCl, and compare it to ⁶⁴Cu-TE2A-9E7.4 more completely, additional autoradiography studies were conducted in SC tumors. The digital autoradiography date showed a higher and significant accumulation with 64Cu-TE2A-9E7.4 than with 64CuCl, confirming the specificity of this radioimmunoconjugate and its high uptake in vivo.

MATERIALS AND METHODS

Cell lines and cultures

The 5T33 murine MM cell line was kindly provided by Dr. Harvey Turner (Nuclear Medicine Service, Fremantle Hospital, Western Australia) with the permission of Dr. Jiri Radl (TNO Institute, Leiden, Netherlands) [38]. Cells were transfected with luciferase cDNA as previously described [25]. 5T33-Luc(+) were cultured in RPMI1640 medium (Gibco, Saint Aubin, France) containing 2 mM L-glutamine and 10% heat-inactivated fetal calf serum (PAA Laboratories / GE Healthcare Europe GmbH) at 37°C, 5% CO₂, 95% humidity.

9E7.4 antibody

The 9E7.4 mAb was produced by immunization of a rat with a 40-amino-acid peptide (GeneCust, Luxembourg) derived from the murine CD138 protein (aa 90–130) (GenBank: CAA80254.1). Its characterization was ensured within the team as previously described [26]. The isotype of this antibody is $IgG2a,\kappa$, and its binding specificity was around 1×10^{-10} M.

Rat IgG2ak isotype control

The Rat IgG2ak antibody (R&D Systems; ref 54447) was chosen as an isotype control. This latter is suitable for use as a negative control to assess non-specific binding of Rat IgG2ak antibodies to mouse cells.

Animal model: subcutaneous tumor model and IV disseminated tumor model

Female C57BL/KalwRij mice were purchased from Envigo and housed under conventional conditions at the Experimental Therapeutic Unit animal facility

(SFR François Bonamy, IRS-UN, University of Nantes, license number: B-44-278). Experiments were approved by the local veterinary committee (reference 00143.01) and carried out in accordance with relevant guidelines and regulations. Mice were 17 weeks old at the time of experiments.

Twelve mice were grafted subcutaneously (SC) with 2.10^6 5T33-Luc(+) cells suspended in $100~\mu L$ of PBS 20 days before the first PET images on both legs. Tumors were grown to a size of 0.3-0.8 cm in diameter.

MM has a high likelihood of disseminating to the bones. For the experimental disseminated model, 1.10^6 5T33-Luc(+) cells were suspended in 100 μ L of PBS and injected via tail vein into 8 mice, 34 days before the first PET images. Mice were monitored for bone marrow lesions by bioluminescence imaging over 33 days.

Bioluminescence imaging

Mice were serially imaged using bioluminescence imaging as previously described [24] to identify, to locate and to follow tumor progression.

The mice were anesthetized with intraperitoneal injection of 100 $\mu L/10g$ of an anesthetic solution (consisting of 1 mL ketamine at 100 mg/mL (Panpharma); 0.5 mL xylazine at 20 mg/mL (Bayer); and 8.5 mL PBS). Mice were injected intraperitoneally with $100\mu L$ luciferin (Interchim, 12 mg/mL) 5 min before being imaged. Mice were imaged in ventral and dorsal positions using a Photon IMAGER $^{\text{TM}}$ (Biospace Lab, Paris, France) for 30 seconds. The images were analyzed using the M3Vision $^{\text{TM}}$ software (Biospace Lab, Paris, France).

Labeling and controls with copper-64 (64Cu)

For *in vivo* experiments, three tracers with ⁶⁴Cu were used: ⁶⁴Cu-TE2A-9E7.4, ⁶⁴Cu-TE2A-IgG2a k Isotype and ⁶⁴CuCl₂. Copper-64 ($t_{1/2}$ = 12.7 h, β^+ ; 17.8%, $E_{\beta^+ max}$ = 656 keV, β^- , 38.4%, $E_{\beta^- max}$ = 573 keV) was obtained from the ARRONAX cyclotron (GIP ARRONAX, Saint-Herblain, France) using the reaction ⁶⁴Ni (p,n)⁶⁴Cu and was delivered as ⁶⁴CuCl, in HCl 0.1N.

To radiolabel the 9E7.4 and the IgG2a k Isotype mAbs, the antibodies were previously modified using a copper chelating agent called TE2A-benzyl isothiocyanate according to the method previously described [36]. Briefly, mAbs were incubated in a solution of 0.1M of EDTA for 2 hours in order to chelate contaminant metals. EDTA was then removed and mAbs were concentrated at 4 mg/mL in carbonate buffer (0.3 M, pH 8.6) using a disposable Amicon Ultra-4 centrifugal unit (Millipore). For conjugation, the chelating agent TE2A-benzyl isothiocyanate was dissolved at 12 mg/mL and added to the mAbs at a ratio of 20 moles of TE2A to 1 mole of antibody. After an incubation overnight, the excess of

TE2A was removed by a PD-10 disposable gel filtration column (GE Healthcare Life Science) eluted with 0.3 M ammonium acetate (pH 7) fractions of 500 μL. For radiolabeling, mAbs in 0.3 M ammonium acetate (pH 7) were incubated with a solution of 244 µL of ⁶⁴CuCl₃ (408 MBq, dissolved in HCl 0.1N) and 60 μL of 2.5 M ammonium acetate buffer (pH 7.0) for 20 minutes at 40°C. Then 10 µL of EDTA (pH 7; 10 mM) were added and a further incubation for 5 minutes at 40°C was performed. Radiochemical purity was determined by thin layer chromatography ITLC-SG, using a citrate buffer (pH 4.5; 0.1 M) and was 83%. The immuno-conjugate labeled with 64Cu was thus secondly purified by size exclusion chromatography using a PD-10 column (Sephadex G25, GE Healthcare). The radiochemical purity was finally assessed by ITLC-SG at 100%. At the end of the radiolabeling, the specific activity for ⁶⁴Cu-TE2A-9E7.4 was 187 MBq/mg and the specific activity for 64Cu-TE2A-IgG2a k Isotype was 338.7 MBq/mg.

The immunoreactivity of 64 Cu-TE2A-9E7.4 was determined using magnetic beads (Pierce, Thermo Scientific) labeled with a 40 amino acids peptide recognized by the 9E7.4 antibody according to the supplier's protocol. One picomole of 64 Cu-TE2A-9E7.4 was incubated 1 hour at room temperature with 20 μ L of coated magnetic beads (10 mg/mL). Using a magnetic rack, supernatants containing non-reactive antibodies and magnetic beads were collected separately. The radioactivity in each fraction was measured in a gamma counter as previously described by Halime et al [36]. The radiolabeling yield and specific activity post-purification of the bioconjugate were 95 \pm 2.8% and 188 \pm 27 MBq mg $^{-1}$ respectively and its immunoreactivity was 81 \pm 7%.

PET imaging

For the SC model, 3 mice were imaged with ¹⁸F-FDG-PET and ⁶⁴Cu-TE2A-9E7.4 (Mice 1 to 3), 3 with ¹⁸F-FDG-PET and ⁶⁴Cu-TE2A-IgG2a k Isotype (Mice 4 to 6) and 6 with ¹⁸F-FDG-PET and ⁶⁴CuCl₂ (Mice 7 to 12).

For the disseminated model, 5 mice were imaged with ¹⁸F-FDG-PET and ⁶⁴Cu-TE2A-9E7.4 (Mice 13 to 17) and 3 mice with ¹⁸F-FDG-PET and ⁶⁴CuCl₂ (Mice 18 to 20).

For ¹⁸F-FDG-PET imaging, mice were fasted overnight (6h to 12h) with free access to water. Mice were warmed for at least one hour, anesthetized with inhaled isoflurane 5%, and intravenously injected with 10 MBq of ¹⁸F-FDG in a volume of 100 μL through the lateral tail vein. Mice were maintained under anesthesia for a 1h uptake period and then scanned (350–650 keV energy window, 20 min listmode acquisition, 3D rebinning followed by OSEM-MAP reconstruction) on a multimodality preclinical imaging system (InveonTM, Siemens Healthcare). CT acquisitions (80 kV, 0.5 mA) were also

performed immediately before the PET imaging. The reconstructed PET images were analyzed using Inveon Research Workplace (Siemens Healthcare). Manually drawn 3-dimensional volumes-of-interest (VOIs) were used to determine tissue uptake values on decay-corrected whole-body coronal images. By assuming a tissue density of 1 g/mL, the VOIs were converted to percentage of the injected radioactive dose per gram of tissue (% ID/g).

For 64 Cu PET studies, similar procedures were followed 24h post- 18 F-FDG-PET imaging, except that no fasting was performed and imaging occurred at 2h and 24 h PI. Each mouse was intravenously injected with 10 MBq of radiotracer (64 Cu-TE2A-9E7.4 or 64 Cu-TE2A-IgG2a k Isotype or 64 CuCl $_2$) in a volume of 100 μ L via the lateral tail vein. According to the 64 Cu decay, the specific activity at the injection time was between 140 MBq/mg and 170 MBq/mg for 64 Cu-TE2A-9E7.4 and between 320 MBq/mg and 335 MBq/mg for 64 Cu-TE2A-IgG2a k Isotype.

Biodistribution study

Tracer biodistribution studies were carried out in all the SC-tumor-bearing mice after PET imaging (n=3 for each group): at 24 h PI for ⁶⁴Cu-TE2A-9E7.4, at 24 h PI for ⁶⁴Cu-TE2A-IgG2ak Isotype and at 2 h and 24 h PI for ⁶⁴CuCl₂. Tumor, blood, and other selected tissues (liver, kidney, gut, lungs, muscle, spleen, skin, brain, heart, flat bone, femur, and stomach) were dissected, weighed and counted on a calibrated and normalized gamma-counter. For each organ, the percentage of injected dose per gram (% ID / g) was calculated. The organ to blood ratios were also compared.

Histology and digital autoradiography of tumors

SC tumors of Mice 1 and 7 were removed, fast-frozen in cold 2-methylbutane solution, embedded in optimal-cutting temperature compound, and cut into 10 µm sections using a cryomicrotome (CM3050 Leica Biosystems®). Sections were mounted on Superfrost™ slides and digital autoradiography images were obtained on a Beaver® imager (Ai4R, Nantes, France). Image analysis was performed on the dedicated software Beamage® (Ai4R, Nantes, France). Adjacent 10 µm slices were stained with hematoxylin-Phoxine-Safran and scanned using a slide-scanner Nanozoomer (Hamamatsu®).

Both femurs of Mouse 13 were collected, formalin-fixed and decalcified for 48 h (Decalc, Histolab). After paraffin-embedding, femurs were cut into 10 µm sections using a RM2255 microtome. Tissue sections were mounted on SuperfrostTM slides. Slices were stained with Hematoxylin-Phoxine-Safran by Cellular and Tissular Imaging Core Facility of Nantes University (MicroPICell) and scanned using a slide scanner, Nanozoomer Hamamatsu[®].

Statistical analysis

Statistical analysis was performed using GraphPad Prism version 7.00. Differences in uptake were tested for significance using the non-parametric Mann-Whitney test for two groups. Assessment of sensitivity and accuracy for ⁶⁴Cu-TE2A-9E7.4 and ¹⁸F-FDG-PET in the disseminated disease model was done using bioluminescence and CT from the PET protocol as a reference. A *p* value below 0.05 was considered significant.

CONCLUSIONS

The anti-CD138 antibody 9E7.4 conjugate to TE2A, radiolabeled with ⁶⁴Cu, showed specific binding to CD138 *in vivo*. Immuno-PET data demonstrated that this radioimmunoconjugate can be used for noninvasive imaging of CD138 expression in MM and has high tumorto-background tissue contrast, superior to ¹⁸F-FDG-PET. On the opposite, the potential of ⁶⁴CuCl₂ as a radiotracer for PET imaging of MM remains uncertain. These data support ⁶⁴Cu-anti-CD138 antibody as a promising imaging tool for selecting patients before antibody-based therapy and RIT in particular. Future optimization studies will include testing CD38 which is expressed at lower levels in the liver than CD138, as a new target. Smaller vectors such as F(ab')2 fragments could also offer faster biodistribution and present less catabolism by the liver.

Author contributions

Fourteen authors significantly contributed to this multi-institutional study or to the development of this manuscript: Study design: Clément Bailly, Sébastien Gouard, Michel Chérel, Françoise Kraeber-Bodéré, Caroline Bodet-Milin. Antibody production, Labeling and controls: Sébastien Gouard, Patricia Remaud-Le Saëc, Mickaël Bourgeois, Raphael Tripier, Zakaria Halime, Ferid Haddad, Alain Faivre-Chauvet. Animal model conception: Clément Bailly, Sébastien Gouard, Marie Lacombe. Acquisition of data: Clément Bailly, Sébastien Gouard, Marie Lacombe, Nicolas Chouin, Caroline Bodet-Milin. Analysis and interpretation of PET data: Clément Bailly, Sébastien Gouard, Marie Lacombe, Michel Chérel, Benjamin Chalopin, Caroline Bodet-Milin, Françoise Kraeber-Bodéré. Drafting of the manuscript: Clément Bailly, Sébastien Gouard, Marie Lacombe. Critical revision: Michel Chérel, Caroline Bodet-Milin, Françoise Kraeber-Bodéré.

ACKNOWLEDGMENTS

The authors would like to thank Catherine Maurel, the Cellular and Tissular Imaging Core Facility of Nantes University (MicroPICell) and specifically Myriam Robard and Stephanie Blandin for their help.

CONFLICTS OF INTEREST

The authors declare that the research was conducted in the absence of any commercial or financial relationships that could be construed as a potential conflicts of interest.

FUNDING

This work has been supported in part by grants from the French National Agency for Research, called "Investissements d'Avenir" IRON Labex n° ANR-11-LABX-0018-01, IGO Labex n° ANR-11-LABX-0016-01), DHU Oncogreffe and ArronaxPlus Equipex n° ANR-11-EQPX-0004.

REFERENCES

- Röllig C, Knop S, Bornhäuser M. Multiple myeloma. The Lancet. 2015; 385:2197–208. https://doi.org/10.1016/ S0140-6736(14)60493-1.
- Rajkumar SV, Dimopoulos MA, Palumbo A, Blade J, Merlini G, Mateos MV, Kumar S, Hillengass J, Kastritis E, Richardson P, Landgren O, Paiva B, Dispenzieri A, et al. International Myeloma Working Group updated criteria for the diagnosis of multiple myeloma. Lancet Oncol. 2014; 15:e538-548. https://doi.org/10.1016/S1470-2045(14)70442-5.
- Terpos E, Dimopoulos MA, Moulopoulos LA. The Role of Imaging in the Treatment of Patients With Multiple Myeloma in 2016. Am Soc Clin Oncol Educ Book. 2016; 35:e407-417. https://doi.org/10.14694/EDBK_159074.
- Bailly C, Leforestier R, Jamet B, Carlier T, Bourgeois M, Guérard F, Touzeau C, Moreau P, Chérel M, Kraeber-Bodéré F, Bodet-Milin C. PET Imaging for Initial Staging and Therapy Assessment in Multiple Myeloma Patients. Int J Mol Sci. 2017; 18. https://doi.org/10.3390/ijms18020445.
- Gambhir SS. Molecular imaging of cancer with positron emission tomography. Nat Rev Cancer. 2002; 2:683–93. https://doi.org/10.1038/nrc882.
- Kraeber-Bodéré F, Rousseau C, Bodet-Milin C, Mathieu C, Guérard F, Frampas E, Carlier T, Chouin N, Haddad F, Chatal JF, Faivre-Chauvet A, Chérel M, Barbet J. Tumor immunotargeting using innovative radionuclides. Int J Mol Sci. 2015; 16:3932–54. https://doi.org/10.3390/ijms16023932.
- Sanderson RD, Yang Y. Syndecan-1: a dynamic regulator of the myeloma microenvironment. Clin Exp Metastasis. 2008; 25:149–59. https://doi.org/10.1007/s10585-007-9125-3.
- Witzig TE, Kimlinger T, Stenson M, Therneau T. Syndecan-1 expression on malignant cells from the blood and marrow of patients with plasma cell proliferative disorders and B-cell chronic lymphocytic leukemia. Leuk Lymphoma. 1998; 31:167–75. https://doi. org/10.3109/10428199809057596.

- Heffner LT, Jagannath S, Zimmerman TM, Lee KP, Rosenblatt J, Lonial S, Lutz RJ, Czeloth N, Osterroth F, Ruehle M, Beelitz MA, Wartenberg-Demand A, Haeder T, et al. BT062, an Antibody-Drug Conjugate Directed Against CD138, Given Weekly for 3 Weeks in Each 4 Week Cycle: Safety and Further Evidence of Clinical Activity. Blood. 2012; 120:4042–4042.
- Kelly KR, Chanan-Khan A, Somlo G, Heffner LT, Siegel DS, Zimmerman TM, Jagannath S, Munshi NC, Lonial S, Roy V, Ruehle M, Chavan S, Patel P, et al. Indatuximab Ravtansine (BT062) In Combination With Lenalidomide and Low-Dose Dexamethasone In Patients With Relapsed and/Or Refractory Multiple Myeloma: Clinical Activity In Len/Dex-Refractory Patients. Blood. 2013; 122:758–758.
- 11. Rizzieri D. Zevalin(*) (ibritumomab tiuxetan): After more than a decade of treatment experience, what have we learned? Crit Rev Oncol Hematol. 2016; 105:5–17. https://doi.org/10.1016/j.critrevonc.2016.07.008.
- 12. Jiang L, Tu Y, Hu X, Bao A, Chen H, Ma X, Doyle T, Shi H, Cheng Z. Pilot Study of (64)Cu(I) for PET Imaging of Melanoma. Sci Rep. 2017; 7:2574. https://doi.org/10.1038/s41598-017-02691-3.
- 13. Chakravarty R, Chakraborty S, Dash A. (64)Cu(2+) Ions as PET Probe: An Emerging Paradigm in Molecular Imaging of Cancer. Mol Pharm. 2016; 13:3601–12. https://doi.org/10.1021/acs.molpharmaceut.6b00582.
- 14. Cai H, Wu J, Muzik O, Hsieh JT, Lee RJ, Peng F. Reduced 64Cu Uptake and Tumor Growth Inhibition by Knockdown of Human Copper Transporter 1 in Xenograft Mouse Model of Prostate Cancer. J Nucl Med. 2014; 55:622–8. https://doi. org/10.2967/jnumed.113.126979.
- 15. Pysz MA, Gambhir SS, Willmann JK. Molecular imaging: current status and emerging strategies. Clin Radiol. 2010; 65:500–16. https://doi.org/10.1016/j.crad.2010.03.011.
- Vij R, Fowler KJ, Shokeen M. New Approaches to Molecular Imaging of Multiple Myeloma. J Nucl Med. 2016; 57:1–4. https://doi.org/10.2967/jnumed.115.163808.
- Turski ML, Thiele DJ. New Roles for Copper Metabolism in Cell Proliferation, Signaling, and Disease. J Biol Chem. 2009; 284:717–21. https://doi.org/10.1074/jbc.R800055200.
- Margalioth EJ, Schenker JG, Chevion M. Copper and zinc levels in normal and malignant tissues. Cancer. 1983; 52:868–72.
- Lopci E, Grassi I, Rubello D, Colletti PM, Cambioli S, Gamboni A, Salvi F, Cicoria G, Lodi F, Dazzi C, Mattioli S, Fanti S. Prognostic Evaluation of Disease Outcome in Solid Tumors Investigated With 64Cu-ATSM PET/CT. Clin Nucl Med. 2016; 41:e87-92. https://doi.org/10.1097/ RLU.0000000000001017.
- Jørgensen JT, Persson M, Madsen J, Kjær A. High tumor uptake of (64)Cu: implications for molecular imaging of tumor characteristics with copper-based PET tracers. Nucl Med Biol. 2013; 40:345–50. https://doi.org/10.1016/j. nucmedbio.2013.01.002.

- 21. Peng F, Lu X, Janisse J, Muzik O, Shields AF. PET of Human Prostate Cancer Xenografts in Mice with Increased Uptake of 64CuCl2. J Nucl Med. 2006; 47:1649–52.
- 22. Kim KI, Jang SJ, Park JH, Lee YJ, Lee TS, Woo KS, Park H, Choe JG, An GI, Kang JH. Detection of Increased 64Cu Uptake by Human Copper Transporter 1 Gene Overexpression Using PET with 64CuCl2 in Human Breast Cancer Xenograft Model. J Nucl Med. 2014; 55:1692–8. https://doi.org/10.2967/jnumed.114.141127.
- Juarez JC, Betancourt O, Pirie-Shepherd SR, Guan X, Price ML, Shaw DE, Mazar AP, Doñate F. Copper Binding by Tetrathiomolybdate Attenuates Angiogenesis and Tumor Cell Proliferation through the Inhibition of Superoxide Dismutase 1. Clin Cancer Res. 2006; 12:4974–82. https:// doi.org/10.1158/1078-0432.CCR-06-0171.
- 24. Chérel M, Gouard S, Gaschet J, Saï-Maurel C, Bruchertseifer F, Morgenstern A, Bourgeois M, Gestin JF, Bodéré FK, Barbet J, Moreau P, Davodeau F. 213Bi radioimmunotherapy with an anti-mCD138 monoclonal antibody in a murine model of multiple myeloma. J Nucl Med. 2013; 54:1597–604. https://doi.org/10.2967/jnumed.112.111997.
- 25. Gouard S, Pallardy A, Gaschet J, Faivre-Chauvet A, Bruchertseifer F, Morgenstern A, Maurel C, Matous E, Kraeber-Bodéré F, Davodeau F, Chérel M. Comparative analysis of multiple myeloma treatment by CD138 antigen targeting with bismuth-213 and Melphalan chemotherapy. Nucl Med Biol. 2014; 41:e30–35. https://doi.org/10.1016/j.nucmedbio.2014.02.008.
- 26. Fichou N, Gouard S, Maurel C, Barbet J, Ferrer L, Morgenstern A, Bruchertseifer F, Faivre-Chauvet A, Bigot-Corbel E, Davodeau F, Gaschet J, Chérel M. Single-Dose Anti-CD138 Radioimmunotherapy: Bismuth-213 is More Efficient than Lutetium-177 for Treatment of Multiple Myeloma in a Preclinical Model. Front Med (Lausanne). 2015; 2:76. https://doi.org/10.3389/fmed.2015.00076.
- Fang J, Nakamura H, Maeda H. The EPR effect: Unique features of tumor blood vessels for drug delivery, factors involved, and limitations and augmentation of the effect. Adv Drug Deliv Rev. 2011; 63:136–51. https://doi. org/10.1016/j.addr.2010.04.009.
- Heneweer C, Holland JP, Divilov V, Carlin S, Lewis JS. Magnitude of enhanced permeability and retention effect in tumors with different phenotypes: 89Zr-albumin as a model system. J Nucl Med. 2011; 52:625–33. https://doi. org/10.2967/jnumed.110.083998.
- 29. Woo SK, Lee TS, Kim KM, Kim JY, Jung JH, Kang JH, Cheon GJ, Choi CW, Lim SM. Anesthesia condition for (18)F-FDG imaging of lung metastasis tumors using small animal PET. Nucl Med Biol. 2008; 35:143–50. https://doi.org/10.1016/j.nucmedbio.2007.10.003.

- Seidel C, Børset M, Hjertner O, Cao D, Abildgaard N, Hjorth-Hansen H, Sanderson RD, Waage A, Sundan A. High levels of soluble syndecan-1 in myeloma-derived bone marrow: modulation of hepatocyte growth factor activity. Blood. 2000; 96:3139–46.
- Rousseau C, Ferrer L, Supiot S, Bardiès M, Davodeau F, Faivre-Chauvet A, Baumgartner P, Wijdenes J, Lacombe M, Barbet J, Guillaume T, Moreau P, Harousseau JL, et al. Dosimetry results suggest feasibility of radioimmunotherapy using anti-CD138 (B-B4) antibody in multiple myeloma patients. Tumour Biol. 2012; 33:679–88. https://doi.org/10.1007/s13277-012-0362-y.
- 32. Jauw YW, Menke-van der Houven van Oordt CW, Hoekstra OS, Hendrikse NH, Vugts DJ, Zijlstra JM, Huisman MC, van Dongen GA. Immuno-Positron Emission Tomography with Zirconium-89-Labeled Monoclonal Antibodies in Oncology: What Can We Learn from Initial Clinical Trials? Front Pharmacol. 2016; 7:131. https://doi.org/10.3389/fphar.2016.00131.
- 33. Abou DS, Ku T, Smith-Jones PM. *In vivo* biodistribution and accumulation of 89Zr in mice. Nucl Med Biol. 2011; 38:675–81. https://doi.org/10.1016/j.nucmedbio.2010.12.011.
- 34. Roosenburg S, Laverman P, Joosten L, Cooper MS, Kolenc-Peitl PK, Foster JM, Hudson C, Leyton J, Burnet J, Oyen WJ, Blower PJ, Mather SJ, Boerman OC, et al. PET and SPECT imaging of a radiolabeled minigastrin analogue conjugated with DOTA, NOTA, and NODAGA and labeled with (64)Cu, (68)Ga, and (111)In. Mol Pharm. 2014; 11:3930–7. https://doi.org/10.1021/mp500283k.
- Dale AV, Pandya DN, Kim JY, Lee H, Ha YS, Bhatt N, Kim J, Seo JJ, Lee W, Kim SH, Yoon YR, An GI, Yoo J. Non-cross-bridged tetraazamacrocyclic chelator for stable (64) cu-based radiopharmaceuticals. ACS Med Chem Lett. 2013; 4:927–31. https://doi.org/10.1021/ml400142s.
- 36. Halime Z, Frindel M, Camus N, Orain PY, Lacombe M, Chérel M, Gestin JF, Faivre-Chauvet A, Tripier R. New synthesis of phenyl-isothiocyanate C-functionalised cyclams. Bioconjugation and (64)Cu phenotypic PET imaging studies of multiple myeloma with the te2a derivative. Org Biomol Chem. 2015; 13:11302–14. https://doi.org/10.1039/c5ob01618e.
- Chakravarty R, Chakraborty S, Vimalnath KV, Shetty P, Sarma HD, Hassan PA, Dash A. 64 CuCl2 produced by direct neutron activation route as a cost-effective probe for cancer imaging: the journey has begun. RSC Adv. 2015; 5:91723–33. https://doi.org/10.1039/C5RA17266G.
- Radl J, Croese JW, Zurcher C, Van den Enden-Vieveen MH, de Leeuw AM. Animal model of human disease. Multiple myeloma. Am J Pathol. 1988; 132:593–7.