www.impactjournals.com/oncotarget/

Serum Golgi protein 73 is not a suitable diagnostic marker for hepatocellular carcinoma

Tianhui Liu^{1,2,*}, Mingjie Yao^{1,*}, Shuhong Liu³, Lu Wang¹, Leijie Wang¹, Jinlin Hou⁴, Xiong Ma⁵, Jidong Jia², Jingmin Zhao³, Hui Zhuang¹, Fengmin Lu¹

¹Department of Microbiology & Infectious Disease Center, School of Basic Medicine, Peking University Health Science Center, Beijing 100191, P.R. China

²Liver Research Center, Beijing Friendship Hospital, Capital Medical University, Beijing Key Laboratory of Translational Medicine in Liver Cirrhosis & National Clinical Research Center of Digestive Diseases, Beijing 100050, P.R. China

³Department of Pathology and Hepatology, Beijing 302 Hospital, Beijing 100039, P.R. China

⁴State Key Laboratory of Organ Failure Research, Guangdong Provincial Key Laboratory of Viral Hepatitis Research, Department of Infectious Diseases, Nanfang Hospital, Southern Medical University, Guangdong Province 510515, P.R. China

⁵State Key Laboratory for Oncogenes and Related Genes, Key Laboratory of Gastroenterology and Hepatology, Ministry of Health, Division of Gastroenterology and Hepatology, Renji Hospital, School of Medicine, Shanghai Jiao Tong University, Shanghai Cancer Institute, Shanghai Institute of Digestive Disease, Shanghai 200001, P.R. China

^{*}These authors contributed equally to this work

Correspondence to: Fengmin Lu, email: lu.fengmin@bjmu.edu.cn Jingmin Zhao, email: jmzhao302@163.com Jidong Jia, email: jia_jd@ccmu.edu.cn

 Keywords: Golgi protein 73, hepatocellular carcinoma, diagnostic marker, cirrhosis

 Received: December 06, 2016

 Accepted: January 11, 2017

 Published: February 01, 2017

ABSTRACT

Golgi protein 73 (GP73) has been suggested as a serum marker for the diagnosis of hepatocellular carcinoma (HCC). However, this has been challenged in recent years. In the present study, we found that the serum GP73 increased in HCC patients with cirrhosis but not in those without cirrhosis. The receiver operating characteristic curve (ROC) analysis demonstrated that serum GP73 had poor performance for differentiating HCC patients from cirrhosis patients. In addition, the immunohistochemistry revealed that aberrant expression of GP73 was primarily observed in cirrhotic and tumor liver tissues from both cirrhosis and HCC patients, but rarely in non-cirrhotic liver tissues from HCC patients without cirrhosis. Moreover, serum Alpha-fetoprotein in HCC patients with cirrhosis decreased sharply after resection of tumor tissue, while the serum GP73 remained stable. These data indicated that the background of cirrhosis was related to the elevation of serum GP73 in HCC patients. In conclusion, serum GP73 is not a suitable diagnostic marker for HCC.

INTRODUCTION

Chronic liver diseases (CLD) can lead to liver fibrosis, cirrhosis and hepatocellular carcinoma (HCC). HCC represents more than 90% of primary liver cancers and is a major global health problem [1–4]. In order to improve patients' prognosis and long-term survival, early diagnosis of HCC is essential to implement curative interventions [5]. Alpha-fetoprotein (AFP) is the most commonly used serological biomarker for HCC [6, 7]. However, the clinical diagnostic accuracy of AFP is unsatisfactory due to low sensitivity and specificity, and is no more recommended by European Association for the Study of the Liver (EASL) [8, 9]. Golgi protein 73 (GP73) is a resident Golgi transmembrane glycoprotein [10]. In normal liver, GP73 is primarily expressed in biliary epithelial cells but rarely in hepatocytes, while increased GP73 expression in hepatocytes appears in advanced liver disease regardless the etiology [11]. Recently, serum GP73 has been reported as a potential marker for diagnosing HCC [12–16]. However, some studies showed that serum levels of GP73 in HCC patients were markedly overlapped with [13, 17, 18] or even lower than those in cirrhotic patients [19, 20]. This may compromise its diagnostic accuracy because most HCC cases develop from cirrhosis [21–23]. Therefore, it is important to further evaluate the diagnostic value of serum GP73 for HCC.

In this retrospective study, the diagnostic performances of serum GP73 to differentiate HCC from precirrhotic CLD or cirrhotic populations were evaluated. In addition, whether the background of cirrhosis accounts for the elevated serum GP73 in HCC patients were explored.

RESULTS

Clinical characteristics of patients

From January 2010 to March 2016, 4,016 CLD patients in Beijing 302 Hospital who fulfilled the study criteria were enrolled. The flowchart of patients is shown in Figure 1 and patient's characteristics are given in Table 1.

Serum levels of GP73 increased significantly in both cirrhosis patients and HCC patients with cirrhosis, but not in HCC patients without cirrhosis

Serum levels of GP73 in HCC patients were significantly higher than that in pre-cirrhotic CLD group (median [interquartile range (IQR)], 133.70 [86.19–197.85]) ng/ml vs. (median [IQR], 43.60 [28.24–61.19]) ng/ml, (P < 0.0001). However, a noticeable increase of serum GP73 was also observed in those HCC tumor-free cirrhosis patients, which was even higher than those of HCC patients (median [IQR], 100.40 [60.66 - 161.80]) ng/ml vs. (median [IQR], 133.70 [86.19 - 197.85]) ng/ml, (P < 0.0001) (Figure 2A).

As we know, most HCC cases developed from cirrhosis, to address whether the increase of serum levels of GP73 in HCC patients were cirrhosis related, the patients were then sub-grouped into the cirrhotic and free-cirrhotic HCC patient groups based on each patient's cirrhotic background. The serum levels of GP73 were higher in HCC patients with cirrhosis, than in those without cirrhosis (median [IQR], 122.00 [79.58–180.50] ng/ml vs. 49.44 [32.19–67.09]) ng/ml, (P < 0.0001) (Figure 2B). Taken together, these results suggested that the elevated serum GP73 observed in HCC patients was possibly cirrhotic background related, but not HCC itself.

Serum GP73 failed to distinguish HCC from cirrhotic patients

The above results and previous reports [13, 17–20] indicated that the serum levels of GP73 in HCC patients were markedly overlapped with, or even worse, lower than that in cirrhotic patients. So it is reasonable to doubt the diagnostic value of serum GP73 for HCC. As shown in Figure 3A, though a 0.834 (95% CI: 0.816–0.850, P < 0.0001) area under the ROC curve for GP73 made it able to distinguish HCC patients from those pre-cirrhotic CLD patients, it dropped to 0.613 (95% CI: 0.595–0.630, P < 0.0001) when cirrhotic patients were used as non-HCC control (Figure 3B). Considering that most HCC patients

were developed from cirrhosis, and serum GP73 could not accurately distinguish HCC patients from those cirrhotic patients free of HCC.

To avoid the possible effect of the background of cirrhosis, the diagnostic values of serum GP73 in HCC patients with cirrhosis and without cirrhosis were then analyzed respectively. The AUROC of GP73 was 0.527 (95% CI: 0.542–0.601) to distinguish HCC patients with cirrhosis from cirrhosis patients, and was 0.538 (95% CI: 0.520–0.557) when to distinguish HCC patients without cirrhosis from pre-cirrhotic CLD patients, respectively (Figure 3C, 3D). In contrast, AFP remained a good diagnostic marker for HCC patients regardless the background of cirrhosis.

Serum levels of GP73 in HCC patients remained stable after tumor tissue resection

To provide further evidence that the elevated serum GP73 in HCC patients was not tumor related, the dynamic change of pre- and post-operation serum AFP and GP73 were observed in a small group of HCC patients who had underwent curative resection. All of the 113 HCC patients in this subgroup had no tumor reoccurrence within half a year after curative operation. The serum levels of AFP in HCC patients decreased dramatically after tumor tissue resection (median [IQR], 246.00 [62.52–845.80] ng/ml *vs.* 5.24 [2.14–20.10]) ng/ml (P < 0.0001), while the serum levels of GP73 remained stable (median [IQR], 96.53 [61.47–150.20] ng/ml *vs.* 93.38 [61.61–136.70]) ng/ml (P = 0.397) (Figure 4).

GP73 predominantly expressed in cirrhotic tissues regardless of HCC

The results above suggested that the elevated serum GP73 was not HCC tumor but cirrhotic background related. To further confirm this speculation, the expression of GP73 in the liver tissue derived from a small group of HCC patients was visualized by immunohistochemistry. As shown in Figure 5A and 5B, large amount of GP73 positive staining cells could be seen in both tumor and non-tumor liver tissues from cirrhotic HCC patients. In detail, strong immunoreactivity (score 4) were seen both in tumor tissues (12/15, 80.0%) from HCC patients with cirrhosis. In those HCC patients without cirrhosis, strong immunoreactivity of GP73 were seen in tumor tissue (8/14, 57.1%), but seldom in paired non-tumor liver tissues (1/14, 7.1%) (Figure 5C and 5D).

Moreover, the patterns of GP73 expression in tumor cells and in hepatocytes within the non-tumor nodules are greatly different. In tumor tissues from HCC patients, GP73 showed a pattern with diffuse coarse-block pattern in perinuclear that concentrated near the lumen of glandular structures, or inside peri-cytomembrane between two layers of hepatocytes. However, in paired cirrhotic

Variables	Pre-cirrhotic CLD	Cirrhosis	HCC(n - 1102)	D
	(n = 845)	(n = 2069)	HCC $(n = 1102)$	Р
Sex (Male/Female)	510/335	1283/786	938/164	0.000
Age (years)*	45.00 (37.00-52.00)	50.00 (44.00-58.00)	52.00 (45.00-59.00)	0.000
$BMI(kg/m^2)^*$	24.49 (22.03-26.59)	23.88 (21.64–26.42)	23.88 (21.71–25.95)	0.019
GP73 (ng/ml)*	43.60 (28.24–61.19)	133.70 (86.19–197.85)	100.40 (60.66–161.80)	0.000
AFP (ng/mL)*	2.13 (1.46-3.12)	3.17 (1.76-8.08)	34.1 (14.60-847.55)	0.000
ALT (U/L)*	26.00 (16.00-49.00)	30.00 (20.00-56.00)	36.00 (24.00-60.00)	0.000
AST (U/L)*	25.00 (19.00-37.00)	42.00 (28.00-72.00)	40.00 (28.00-70.00)	0.000
PLT (10 ⁹ /L)*	182.50 (149.00-220.00)	90.00 (57.00-138.00)	135.00 (89.00–181.50)	0.000

 Table 1: Demographic and laboratory characteristics of 4,016 patients

Note: *Quantitative variables are expressed as median (P25, P75) for abnormal distribution.

Abbreviation: BMI = Body mass index, GP73 = Golgi protein 73, AFP = Alpha-fetoprotein, ALT = Alanine transaminase, AST = Aspartate transaminase, PLT = Platelet. *P* values were calculated by chi-square test or Kruskal-Wallis test. *P* value of < 0.05 (two sided) was considered as significant and written in bold text.

non-tumor tissues from the HCC patients, as well as from the CLD patients with cirrhosis, diffuse fine-granular in the cytoplasm was the major pattern of GP73 distribution.

The following multivariate analysis provided additional evidence not to support GP73 as a HCC diagnostic marker. There were no correlation between serum GP73 levels and the biological characteristics of HCC, including tumor size, degree of tumor differentiation, tumor-nodemetastasis (TNM) stage and AFP. In contrast, the results indicated that higher serum GP73 levels were independently associated with several fibrosis/cirrhosis relevant parameters, such as higher gamma glutamyl transpeptidase, total bile acid, PT and lower albumin, respectively (Table 2).

DISCUSSION

In the present study, we found that serum GP73 increased only in HCC patients with cirrhosis, but not in those without cirrhosis. The AUROC of serum GP73 for diagnosing HCC was as low as 0.613 (95% CI: 0.595–0.630, P < 0.0001) when cirrhotic patients were used as controls. In addition, our data also showed that serum GP73 could not distinguish HCC patients with cirrhosis from cirrhosis patients. These data strongly suggested that serum GP73 has no diagnostic value for HCC.

Different from the report by Mao *et al.* who claimed that serum GP73 has high sensitivity and specificity

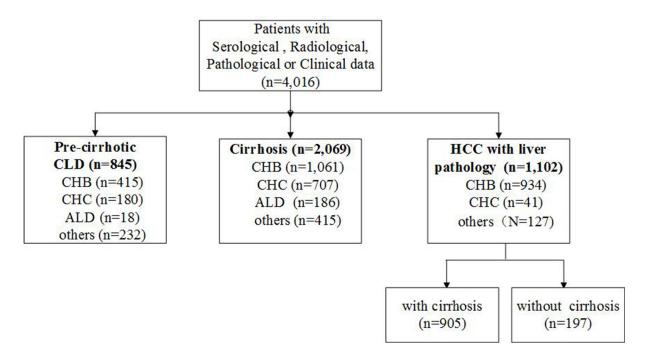

Figure 1: Patients' flowchart, data provided in absolute numbers.

Variables -	Unstandardized Coefficients		Standardized Coefficients Beta	– P	95.0% CI	
variables	B Std. Error	Lower Bound			Upper Bound	
(Constant)	30.87	100.86		0.760	-167.46	229.20
Age	0.21	0.27	0.03	0.435	-0.32	0.75
Height	0.39	0.53	0.04	0.466	-0.66	1.43
Weight	-0.17	0.26	-0.03	0.503	-0.69	0.34
Tumor size	0.78	0.93	0.04	0.399	-1.04	2.61
Tumor differentiation degree	-1.24	6.43	-0.01	0.848	-13.88	11.41
TNM stage	3.72	3.36	0.05	0.269	-2.89	10.33
PLT	0.03	0.05	0.03	0.575	-0.07	0.13
ALB	-2.40	0.71	-0.18	0.001	-3.79	-1.00
PA	-0.13	0.06	-0.12	0.034	-0.26	-0.01
TBiL	-0.03	0.07	-0.02	0.705	-0.16	0.11
ALT	0.00	0.04	0.02	0.898	-0.07	0.08
AST	-0.03	0.04	-0.08	0.519	-0.11	0.05
ALP	-0.02	0.04	-0.03	0.499	-0.10	0.05
GGT	0.12	0.03	0.20	0.000	0.07	0.18
TBA	0.27	0.13	0.11	0.044	0.01	0.53
CHE	0.00	0.00	0.00	0.927	0.00	0.00
CEA	0.00	0.00	-0.03	0.513	0.00	0.00
AFP	0.00	0.00	-0.04	0.307	-0.01	0.00
PT	6.72	1.94	0.16	0.001	2.90	10.54
INR	-4.22	4.88	-0.04	0.387	-13.81	5.37

 Table 2: Predictive variables for increased GP73 by multivariate analysis using linear regression analysis model in patients with HCC

*Abbreviation: PLT = Platelet, ALB = Albumin, PA = Prealbumin, Tbil = Total bilirubin, ALT = Alanine transaminase, AST = Aspartate transaminase, ALP = Alkaline phosphatase, GGT = Gamma glutamyl transpeptidase, TBA = Total bile acid, CHE = Cholinesterase, CEA = Carcino-embryonic antigen, AFP = Alpha-fetoprotein, PT = Prothrombin time, INR = International normalized ratio.

in the diagnosis of HCC [12], the results here clearly excluded that serum GP73 is a good diagnostic marker for HCC. The main reason for this discrepancy could be the selection of non-HCC control groups. In Mao's study, the control group composed more healthy subjects and HBV carriers but less cirrhotic patients, and this precluded them evaluating the performance of serum GP73 to differentiate HCC from cirrhosis. Considering that most HCC cases develop from cirrhosis [21–23], their conclusion is of limited significance or even misleading in real clinical scenario. Though some other studies thereafter did include cirrhosis in the control group, the relatively small numbers of patients prevented them from reaching convincing conclusion [13, 14].

Different with the dramatic decrease of serum AFP in HCC patients with cirrhosis, the serum levels of GP73 remained stable resection of tumor tissue. In addition, we found that serum levels of GP73 in patients with HCC were not correlated with tumor size and differentiation status.

Serum levels of GP73 were highly correlated with the *in situ* GP73 expression in non-tumor liver tissues from HCC patients, no matter whether there is cirrhotic background or not. Furthermore, immunohistochemistry demonstrated that increased expression of GP73 was only observed in cirrhotic liver tissues of patients regardless of HCC. Interestingly, the expression of GP73 showed different pattern in tumor cells and in aberrant regenerative hepatocytes in nodules. GP73 mainly localized around nuclear in tumor cells, while mainly localized in the cytoplasm in cirrhotic nodules. These data indicated that GP73 might have different biological functions in tumor cells and in aberrant regenerative hepatocytes in nodules. However, further studies are needed to explore the possible pathological role both in HCC and cirrhosis.

Put together, all these evidences suggested that it is the cirrhotic background of the liver but not the HCC itself

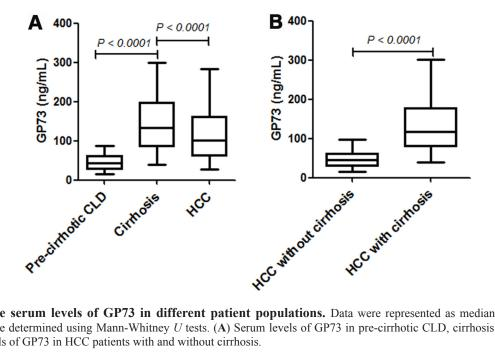

Figure 2: The serum levels of GP73 in different patient populations. Data were represented as median (IQR). Significant differences were determined using Mann-Whitney U tests. (A) Serum levels of GP73 in pre-cirrhotic CLD, cirrhosis and HCC patients. (B) Serum levels of GP73 in HCC patients with and without cirrhosis.

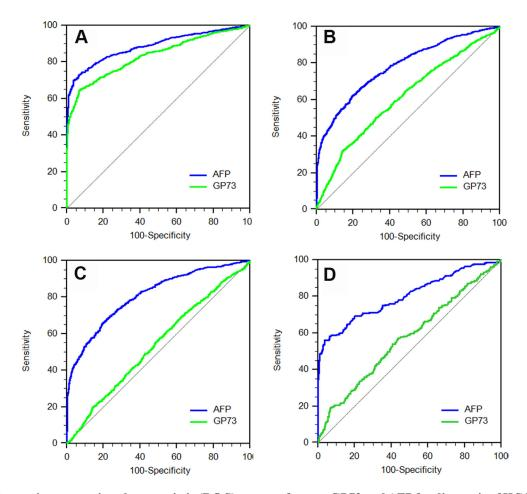

Figure 3: The receiver operating characteristic (ROC) curves of serum GP73 and AFP for diagnosis of HCC in different patient populations. (A) ROC curve for differentiating HCC patients from pre-cirrhotic CLD patients. (B) ROC curve for differentiating HCC patients from cirrhosis patients. (C) ROC curve for differentiating HCC patients with cirrhosis from cirrhosis patients. (D) ROC curve for differentiating HCC patients without cirrhosis from pre-cirrhotic CLD patients.

that is associated with the elevation of serum GP73 in HCC patients. Consistent with our findings, Qiao *et al.* had also noticed that the increased serum GP73 in CHB patients with cirrhosis [24], and GP73 positive cells in the liver were gradually increased with the severity of liver fibrosis [25]. Therefore, serum GP73 could be considered a potential

marker for cirrhosis. Of note, further studies are needed to evaluate the diagnostic performance of serum GP73.

In conclusion, we demonstrated that the cirrhotic background of the liver is associated with the elevation of serum GP73 in HCC patients, and serum GP73 is not a marker for HCC diagnosis.

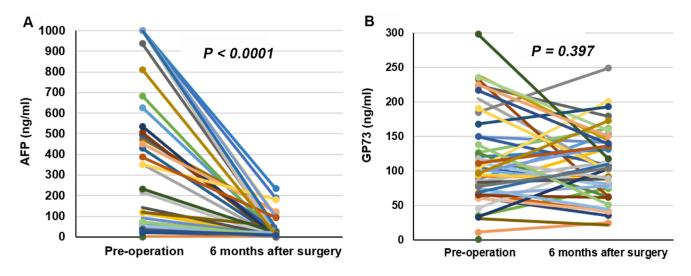

Figure 4: Dynamic changes of serum AFP and GP73 after operation. (A) Dynamic changes of serum AFP after operation. (B) Dynamic changes of serum GP73 after operation.

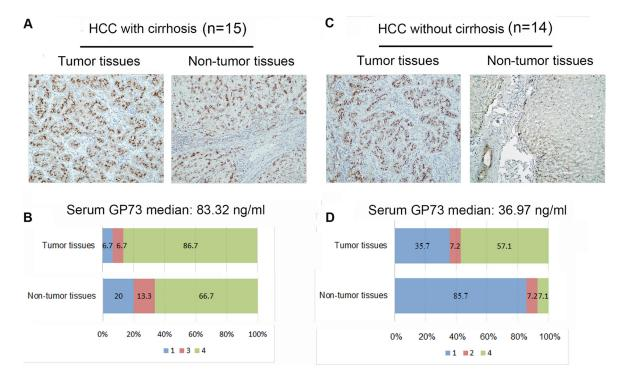

Figure 5: Immunoreactivity of GP73 in liver tissues from HCC patients. (A and B) Representative immunoreactivity of GP73 in tumor and cirrhotic tissues from the same HCC patient with cirrhosis (n = 15). (C and D) Representative immunoreactivity of GP73 protein in tumor and non-tumor liver tissues from the same HCC patient without cirrhosis (n = 14). According to the average percentage of GP73 positive hepatocytes in ten high power fields (×400) of each sample, the immunoreactivity of GP73 was graded as 0–5% (0), 6%–25% (1), 26%–50% (2), 51–75% (3), 76%–100% (4).

MATERIALS AND METHODS

Patients

This retrospective study recruited consecutive CLD patients between January 2010 and March 2016 in Beijing 302 Hospital with pre-cirrhotic CLD, cirrhosis as well as HCC (Table 1). The enrolled HCC patients either underwent percutaneous liver biopsy or curative surgery had been diagnosed by pathologic examination following the Practice Guidelines [26].

For CLD patients, the diagnosis of chronic hepatitis B (CHB) was based on hepatitis B surface antigen (HBsAg) positive for more than 6 months, with clinical or laboratory signs of chronic hepatitis [29]. The diagnosis of chronic hepatitis C (CHC) was based on the detection of both hepatitis C virus (HCV) antibodies and HCV RNA in the presence of signs of chronic hepatitis [30]. The diagnosis of alcoholic liver disease (ALD) was based on documentation of excess alcohol consumption (> 30 g/d) and the presence of clinical and/or biological abnormalities suggestive of liver injury [31]. The other CLD patients, including non-alcoholic fatty liver disease (NAFLD), autoimmune hepatitis (AIH) and primary biliary cirrhosis (PBC), were diagnosed per corresponding guidelines [32–34].

For the clinically diagnosis of cirrhosis, one of the following criteria should be met: 1. Endoscopy: esophageal varices, exclusion of non-cirrhotic portal hypertension. 2. If no endoscopy, two of the following criteria should be met: 2.1 Typical findings of CT or MRI with one of the following observations: irregular liver surface, granular or nodular liver parenchyma, with or without splenomegaly (thickness of spleen > 4 cm or > 5 pediclerib units). 2.2 Platelet count of less than 100,000/mm3 excluding the other possible causes. 2.3 Serum albumin less than 3.5 g/dL, or prothrombin time (PT) prolonged or international normalized ratios (INR) > 1.3 (anticoagulants or thrombolytic drugs discontinued more than 7 days) [27, 28]. For pre-cirrhotic CLD cases, the CLD patients who fulfilled the above criteria for clinically diagnosis of cirrhosis were excluded.

This study was approved by the Ethics Committee of Beijing 302 Hospital and informed consent forms were signed by the participants.

Measurement of serum levels of GP73 and AFP

Quantitative detection of serum GP73 was performed by using commercially available double-antibody sandwich enzyme-linked immunosorbent assay (ELISA) kit (Hotgen Biotech Inc., Beijing, China), according to the manufacturer's protocol. Serum AFP was determined by using electrochemiluminescence immunoassay system Cobas E601 (Roche, Mannheim, Germany).

Immunohistochemistry

Deparaffinized sections from tissue were microwaved in 10 mM citrate buffer (pH 6.0), exposed to 3% hydrogen peroxide for 20 min and blocked with 25% goat serum for 45 min. The sections were incubated with rabbit anti-GOLPH2 antibodies (ab109628, 1:1000 dilution; abcam, Cambridge, UK) for 2 h at 37°C incubator, and then incubated with Universal anti-Mouse/Rabbit-HRP (D-3004, Supervision) for 30min at room temperature. The staining of GP73 was visualized using DAB color kit (MXB).

According to the average percentage of GP73 positive hepatocytes in ten high power fields (×400) of each sample, the immunoreactivity of GP73 was graded as 0-5% (0), 6%-25% (1), 26%-50% (2), 51-75% (3), 76%-100% (4).

Statistical analysis

All statistical analyses were performed with MedCalc (15.8.1) software. The difference between groups was tested using the Kruskal-Wallis test. The area under the receiver operating characteristic (ROC) curve (AUC) was used to evaluate the diagnostic performance. All tests of significance were two-tailed and P < 0.05 was considered statistically significant.

ACKNOWLEDGMENTS

Grateful acknowledgement is made to Professor Anna Suk-fong Lok who gave us considerable help by means of suggestion, comments and criticism during the paper writing process. In addition, we deeply appreciate the contribution to this paper made in various ways by our colleagues and all the patients who participated in this study.

CONFLICTS OF INTEREST

The authors have declared that no conflicts of interest exists.

FINANCIAL SUPPORT

This work was supported by the National S & T Major Project for Infectious Diseases (No.2012ZX10002005 and 2013ZX10002004), the project from Beijing Municipal Science and Technology Commission (No. Z161100000116047 and D161100002716003), the National Natural Science Foundation of China (No. 81372603 and 81471938), the 111 Project (B07001), Research Found of Capital Medical Development(Grant No. 2014-2-5032), and the project from Beijing Municipal Administration of Hospitals Clinical Medicine Development of Special Funding Support, code (XMLX201606).

REFERENCES

- Ganem D, Prince AM. Hepatitis B virus infection—natural history and clinical consequences. N Engl J Med. 2004; 350:1118–29. doi: 10.1056/NEJMra031087.
- Lok AS, McMahon BJ. Chronic hepatitis B. Hepatology. 2007; 45:507–39. doi: 10.1002/hep.21513.
- Thein HH, Yi Q, Dore GJ, Krahn MD. Estimation of stagespecific fibrosis progression rates in chronic hepatitis C virus infection: a meta-analysis and meta-regression. Hepatology. 2008; 48:418–31. doi: 10.1002/hep.22375.
- Yang JD, Roberts LR. Hepatocellular carcinoma: A global view. Nat Rev Gastroenterol Hepatol. 2010; 7:448–58. doi: 10.1038/nrgastro.2010.100.
- Amarapurkar D, Han KH, Chan HL, Ueno Y, Asia-Pacific Working Party on Prevention of Hepatocellular C. Application of surveillance programs for hepatocellular carcinoma in the Asia-Pacific Region. J Gastroenterol Hepatol. 2009; 24:955–61. doi: 10.1111/j.1440-1746.2009.05805.x.
- Aghoram R, Cai P, Dickinson JA. Alpha-foetoprotein and/ or liver ultrasonography for screening of hepatocellular carcinoma in patients with chronic hepatitis B. Cochrane Database Syst Rev. 2012:CD002799. doi: 10.1002/14651858. CD002799.pub2.
- Yao M, Zhao J, Lu F. Alpha-fetoprotein still is a valuable diagnostic and prognosis predicting biomarker in hepatitis B virus infection-related hepatocellular carcinoma. Oncotarget. 2016; 7:3702–8. doi: 10.18632/oncotarget.6913.
- Bruix J, Sherman M, American Association for the Study of Liver D. Management of hepatocellular carcinoma: an update. Hepatology. 2011; 53:1020–2. doi: 10.1002/ hep.24199.
- European Association For The Study Of The L, European Organisation For R, Treatment Of C. EASL-EORTC clinical practice guidelines: management of hepatocellular carcinoma. J Hepatol. 2012; 56:908–43. doi: 10.1016/j.jhep.2011.12.001.
- Munro S. Localization of proteins to the Golgi apparatus. Trends Cell Biol. 1998; 8:11–5.
- Kladney RD, Cui X, Bulla GA, Brunt EM, Fimmel CJ. Expression of GP73, a resident Golgi membrane protein, in viral and nonviral liver disease. Hepatology. 2002; 35:1431–40. doi: 10.1053/jhep.2002.32525.
- Mao Y, Yang H, Xu H, Lu X, Sang X, Du S, Zhao H, Chen W, Xu Y, Chi T, Yang Z, Cai J, Li H, et al. Golgi protein 73 (GOLPH2) is a valuable serum marker for hepatocellular carcinoma. Gut. 2010; 59:1687–93. doi: 10.1136/ gut.2010.214916.
- Marrero JA, Romano PR, Nikolaeva O, Steel L, Mehta A, Fimmel CJ, Comunale MA, D'Amelio A, Lok AS, Block TM. GP73, a resident Golgi glycoprotein, is a novel serum marker for hepatocellular carcinoma. J Hepatol. 2005; 43:1007–12. doi: 10.1016/j.jhep.2005.05.028.
- 14. Hu JS, Wu DW, Liang S, Miao XY. GP73, a resident Golgi glycoprotein, is sensibility and specificity for hepatocellular

carcinoma of diagnosis in a hepatitis B-endemic Asian population. Med Oncol. 2010; 27:339–45. doi: 10.1007/s12032-009-9215-y.

- Li X, Wu K, Fan D. Serum Golgi Phosphoprotein 2 level: a better marker than alpha-fetoprotein for diagnosing early hepatocellular carcinoma. Hepatology. 2009; 50:325. doi: 10.1002/hep.23028.
- Wang Y, Yang H, Xu H, Lu X, Sang X, Zhong S, Huang J, Mao Y. Golgi protein 73, not Glypican-3, may be a tumor marker complementary to alpha-Fetoprotein for hepatocellular carcinoma diagnosis. J Gastroenterol Hepatol. 2014; 29:597–602. doi: 10.1111/jgh.12461.
- Wang M, Long RE, Comunale MA, Junaidi O, Marrero J, Di Bisceglie AM, Block TM, Mehta AS. Novel fucosylated biomarkers for the early detection of hepatocellular carcinoma. Cancer Epidemiol Biomarkers Prev. 2009; 18: 1914–21. doi: 10.1158/1055-9965.epi-08-0980.
- Hou SC, Xiao MB, Ni RZ, Ni WK, Jiang F, Li XY, Lu CH, Chen BY. Serum GP73 is complementary to AFP and GGT-II for the diagnosis of hepatocellular carcinoma. Oncol Lett. 2013; 6:1152–8. doi: 10.3892/ol.2013.1522.
- Tian L, Wang Y, Xu D, Gui J, Jia X, Tong H, Wen X, Dong Z, Tian Y. Serological AFP/Golgi protein 73 could be a new diagnostic parameter of hepatic diseases. Int J Cancer. 2011; 129:1923–31. doi: 10.1002/ijc.25838.
- Morota K, Nakagawa M, Sekiya R, Hemken PM, Sokoll LJ, Elliott D, Chan DW, Dowell BL. A comparative evaluation of Golgi protein-73, fucosylated hemopexin, alpha-fetoprotein, and PIVKA-II in the serum of patients with chronic hepatitis, cirrhosis, and hepatocellular carcinoma. Clin Chem Lab Med. 2011; 49:711–8. doi: 10.1515/cclm.2011.097.
- Sangiovanni A, Prati GM, Fasani P, Ronchi G, Romeo R, Manini M, Del Ninno E, Morabito A, Colombo M. The natural history of compensated cirrhosis due to hepatitis C virus: A 17year cohort study of 214 patients. Hepatology. 2006; 43:1303– 10. doi: 10.1002/hep.21176.
- Ioannou GN, Splan MF, Weiss NS, McDonald GB, Beretta L, Lee SP. Incidence and predictors of hepatocellular carcinoma in patients with cirrhosis. Clin Gastroenterol Hepatol. 2007; 5:938–45, 45.e1-4. doi: 10.1016/j.cgh.2007.02.039.
- Lok AS, Seeff LB, Morgan TR, di Bisceglie AM, Sterling RK, Curto TM, Everson GT, Lindsay KL, Lee WM, Bonkovsky HL, Dienstag JL, Ghany MG, Morishima C, et al. Incidence of hepatocellular carcinoma and associated risk factors in hepatitis C-related advanced liver disease. Gastroenterology. 2009; 136:138–48. doi: 10.1053/j.gastro.2008.09.014.
- Qiao Y, Chen J, Li X, Wei H, Xiao F, Chang L, Zhang R, Hao X, Wei H. Serum gp73 is also a biomarker for diagnosing cirrhosis in population with chronic HBV infection. Clin Biochem. 2014; 47:216–22. doi: 10.1016/j.clinbiochem.2014.08.010.
- Wei H, Li B, Zhang R, Hao X, Huang Y, Qiao Y, Hou J, Li X, Li X. Serum GP73, a marker for evaluating progression in patients with chronic HBV infections. PLoS One. 2013; 8:e53862. doi: 10.1371/journal.pone.0053862.

- Chinese Society of Liver Cancer CA-CA, Chinese Society of Clinical Oncology CA-CA, Liver Cancer Study Group CSoHCMA, Chinese Pathological Group of Hepatobiliary T, Liver T. [Expert consensus on the scheme of pathological diagnosis of primary liver cancer]. [Article in Chinese]. Zhonghua Gan Zang Bing Za Zhi. 2011; 19:254–6.
- Chen YP, Dai L, Wang JL, Zhu YF, Feng XR, Hou JL. Model consisting of ultrasonographic and simple blood indexes accurately identify compensated hepatitis B cirrhosis. J Gastroenterol Hepatol. 2008; 23:1228–34. doi: 10.1111/j.1440-1746.2008.05421.x.
- Lee HS, Kim JK, Cheong JY, Han EJ, An SY, Song JH, Jung YJ, Jeon SC, Jung MW, Jang EJ, Cho SW. Prediction of compensated liver cirrhosis by ultrasonography and routine blood tests in patients with chronic viral hepatitis. Korean J Hepatol. 2010; 16:369–75. doi: 10.3350/kjhep.2010.16.4.369.
- 29. Terrault NA, Bzowej NH, Chang KM, Hwang JP, Jonas MM, Murad MH. AASLD guidelines for treatment of chronic hepatitis B. Hepatology. 2016; 63:261–83. doi: 10.1002/hep.28156.
- 30. Hepatitis C guidance: AASLD-IDSA recommendations for testing, managing, and treating adults infected with hepatitis

C virus. Hepatology. 2015; 62: 932–54. doi: 10.1002/ hep.27950.

- O'Shea RS, Dasarathy S, McCullough AJ. Alcoholic liver disease. Hepatology. 2010; 51:307–28. doi: 10.1002/ hep.23258.
- Lindor KD, Gershwin ME, Poupon R, Kaplan M, Bergasa NV, Heathcote EJ. Primary biliary cirrhosis. Hepatology. 2009; 50:291–308. doi: 10.1002/hep.22906.
- Manns MP, Czaja AJ, Gorham JD, Krawitt EL, Mieli-Vergani G, Vergani D, Vierling JM. Diagnosis and management of autoimmune hepatitis. Hepatology. 2010; 51:2193–213. doi: 10.1002/hep.23584.
- 34. Chalasani N, Younossi Z, Lavine JE, Diehl AM, Brunt EM, Cusi K, Charlton M, Sanyal AJ. The diagnosis and management of non-alcoholic fatty liver disease: practice Guideline by the American Association for the Study of Liver Diseases, American College of Gastroenterology, and the American Gastroenterological Association. Hepatology. 2012; 55:2005–23. doi: 10.1002/hep.25762.