Therapy to target renal cell carcinoma using ¹³¹I-labeled B7-H3 monoclonal antibody

Gongcheng Wang^{1,*}, Ziyu Wu^{2,*}, Yunyan Wang^{1,*}, Xueqin Li³, Guangbo Zhang⁴ and Jianquan Hou⁵

¹ Department of Urology, Huai'an First People's Hospital, Nanjing Medical University, Huai'an, Jiangsu, China

² Department of Urology, Huai'an Hospital Affiliated of Xuzhou Medical College and Huai'an Second People's Hospital, Huai'an, Jiangsu, China

³ Department of Gerontology, Huai'an First People's Hospital, Nanjing Medical University, Huai'an, Jiangsu, China

⁴ Department of Clinical Immunology Laboratory, The First Affiliated Hospital of Soochow University, Suzhou, Jiangsu, China

Published: April 02, 2016

⁵ Department of Urology, The First Affiliated Hospital of Soochow University, Suzhou, Jiangsu, China

* These authors have contributed equally to this work

Correspondence to: Jianguan Hou, email: xf192@163.com

Keywords: B7-H3; mice, nude; renal cell carcinoma; targeting therapy; monoclonal antibody

Received: July 19, 2015 **Accepted**: March 18, 2016

ABSTRACT

B7-H3 is a tumor-associated antigen that plays a critical role in potential tumortargeted therapy. In this study, we aimed to assess the radiobiological effect of ¹³¹I-labeled B7-H3 monoclonal antibody (¹³¹I-4H7) in nude mice with human renal cell carcinoma (RCC) and evaluate the effect of ¹³¹I-4H7 on RCC treatment. The radiobiological activity and tumor uptake of ¹³¹I-4H7, and its effect on tumor growth were measured. ¹³¹I-4H7 was absorbed by the tumor and reached its maximal uptake rate (3.32% injected dose [ID]/g) at 24 h, at which point the drug concentration in the tumor was 7.36-, 2.06-, 1.80-, and 2.78-fold higher than that in muscle, kidneys, liver, and heart, respectively. Measurements and positron emission tomography– computed tomography imaging showed that tumor development was significantly inhibited by ¹³¹I-4H7. HE staining revealed that ¹³¹I-4H7 significantly injures tumor cells. Our results suggest that ¹³¹I-4H7 is markedly absorbed by the tumor and did suppress the development of RCC xenografted tumors in nude mice, which might provide a new candidate for antibody-mediated targeted radiotherapy in human RCC.

INTRODUCTION

Renal cell carcinoma (RCC) is the most common malignant tumor in the adult kidney, accounting for 2.0-3.0% of all human malignancies [1], and its occurrence has increased in recent years [2-4].The incidence of RCC worldwide is approximately 209, 000 new cases per year and 102, 000 deaths per year [5]. In the United States, it is estimated that there will be ~61, 560 new cases and 14, 080 deaths of kidney and renal pelvis cancer in 2015 [6]. Recent studies have clearly shown that the clear-cell tumor subtype is the most frequent, accounting for >80% of all RCCs [7, 8]. Radical surgery is the most effective treatment option for early stage RCC. Unfortunately, 15-25% of patients present with a metastatic disease at the time of diagnosis and 30% of the localized disease will relapse into a metastatic setting during the years following surgery. The lack of any demonstrable efficacy from chemotherapy and radiation therapy in advanced RCC has led to a 5.0-year survival rate ranging from 5.0 to 10.0% [9, 10].

B7-H3, a member of the B7 immunoregulatory family, was identified in 2001 by database searches of a human dendritic cell-derived cDNA library [11]. B7-H3 is broadly expressed at the transcriptional level and is found in a wide spectrum of both human solid tumors and normal tissues, while at the protein level, B7-H3 can be expressed in dendritic cells and in the liver, lungs, and prostate as well as in most tumor cell lines. B7-H3 was identified as the most differentially expressed cell-surface tumor-specific endothelial marker [12]. Studies have shown that tumor B7-H3 expression is correlated with poor patient survival in both clear cell RCC (ccRCC) and urothelial cell carcinoma [13, 14]. Qin et al. [15]. found that the

expression of B7-H3 was not only detected in ccRCC specimens, but was also confirmed in RCC vasculature, and that the vascular B7-H3 expression was associated with multiple adverse clinical and pathologic features. In addition, B7-H3 expression in tumor vasculature was also correlated with poor survival, suggesting that this ligand might play an important role in tumor cell migration [15, 16]; therefore, B7-H3 might be a useful target for tumor-specific antiangiogenic therapies [17].

Targeted therapy, which has radically altered the treatment of late-stage RCC in recent years, relies on the following two main groups of agents: vascular endothelial growth factor (VEGF)-targeting drugs and mammalian target of rapamycin (mTOR) inhibitors. Nevertheless, despite recent success, complete response to antiangiogenic therapies is rare. One study showed that 80.95% of patients receiving ¹³¹I-B7-H3 monoclonal antibody (8H9) salvage therapy had prolonged survival times after a central nervous system (CNS) neuroblastoma relapse [18]. These findings led us to hypothesize that the specific expression of B7-H3 in the RCC vasculature system could make it a prominent carrier for B7-H3 image- and receptor-mediated targeted radiotherapy. Utilizing ¹³¹I as a radiotherapeutic nuclide and monoclonal antibody B7-H3 (4H7) as a carrier, the feasibility and efficacy of B7-H3-mediated ¹³¹I-4H7 targeted radiotherapy was analyzed in a human RCC xenograft model.

RESULTS

Clinical tissue samples and immunohistochemical staining

Immunohistochemical (IHC) staining analysis showed significantly more B7-H3 staining in the tumor cells, tumor vasculatures, and stroma of the ccRCC samples than in normal renal specimens (Figure 1A-1D), which was consistent with the previously reported study results [16].

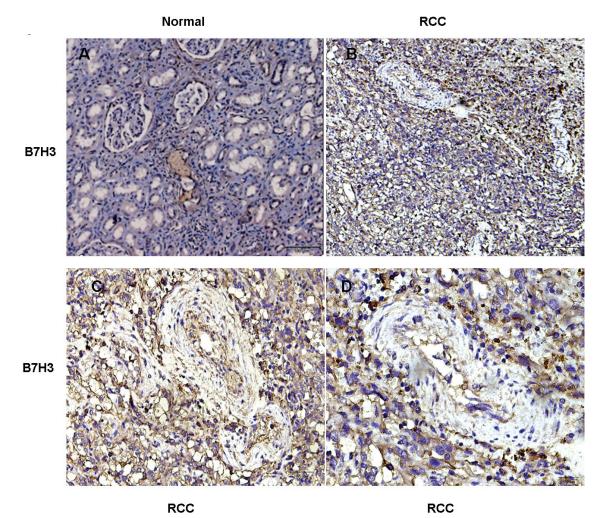

Figure 1: Immunohistochemical staining for B7-H3 in clinical specimens. A. In normal renal tissue, renal tubules were positive staining for B7-H3 and the stroma were negative; **B.-D.** In RCC tissue, B7-H3 was positive staining extensively, including the tumor cells, vasculature, and the stroma. Representative images are shown (n = 8) (A: ×100, B: ×100, C: ×200, D: ×400).

Chemistry and radiochemistry

¹³¹I-4H7 and ¹³¹I-mIgG were prepared and the radiochemical purities of both were >95%. The *in vitro* stability of ¹³¹I-4H7 in PBS (pH 7.4) at 37°C is shown in Figure 2. After 72 h of incubation, >95% of the ¹³¹I-4H7 and ¹³¹I-mIgG remained intact in PBS.

Biodistribution studies

Tissue distribution data for ¹³¹I-4H7 and ¹³¹I-mIgG in tumor-bearing nude mice are given as the percentage of administered activity per gram of tissue (%ID/g) (Figure 3). *In vivo* biodistribution of injected ¹³¹I-4H7 and ¹³¹I-mIgG was examined in these mice.

For ¹³¹I-4H7, the tumor uptake was determined to be 2.72 ± 0.49 , 2.32 ± 0.77 , 2.25 ± 0.69 , 3.32 ± 0.46 , 1.34 ± 0.20 , and $1.13 \pm 0.28\%$ ID/g at 2.0, 4.0, 8.0, 24, 48, and 72 h, respectively. Its uptake rate peaked at 24 h, at which point the drug concentration in the tumor was 7.36-, 2.06-, 1.80-, 1.67-, and 2.78-fold higher than that in the muscle, kidneys, liver, lung and heart, respectively (Figure 3A). For ¹³¹I-mIgG, the tumor uptake was 2.46 ± 0.48 , 2.21 ± 1.73 , 2.15 ± 0.69 , 2.67 ± 0.29 , 1.33 ± 0.20 , and $1.11 \pm 0.28\%$ ID/g at 2.0, 4.0, 8.0, 24, 48, and 72 h, respectively.

Its uptake rate also peaked at 24 h, at which point the drug concentration in the tumor was 5.02-, 1.58-, 1.39-, 1.29-, and 2.09-fold higher than that in muscle, kidneys, liver, lung and heart, respectively (Figure 3B), ¹³¹I-4H7 exhibited $7.39 \pm 1.11\%$ ID/g liver uptake compared with $6.36 \pm 1.11\%$ ID/g in ¹³¹I-mIgG at 2.0 h post-injection (Figure 3A-3B). 131 I-4H7 showed 5.67 ± 0.68% ID/g of kidney uptake, which is higher than that of ¹³¹I-mIgG (4.64 \pm 0.68% ID/g) at 2.0 h pi (Figure 3A and 3B). It might be the reason that 4H7 metabolized mainly through the liver and kidneys. The nonspecific uptake in the muscle was at a very low level for both tracers. ¹³¹I-4H7 exhibited greater tumor uptake at the early time point and better tumor retention, indicating a longer circulation time. In addition, ¹³¹I-4H7 showed greater tumor uptake compared to that of ¹³¹I-mIgG, and the ¹³¹I-4H7 tumor/kidney ratio of was significantly higher than that of ¹³¹I-mIgG (Figure 3C). Similar tumor/muscle, tumor/liver, and tumor/heart ratios were observed for both 131I-4H7 and 131I-mIgG (Figure 3C).

Positron emission tomography /computed tomography (PET-CT) imaging studies

The effect of ¹³¹I-4H7, ¹³¹I-mIgG, ¹³¹I, and saline on tumor xenograft growth in nude mice was evaluated by

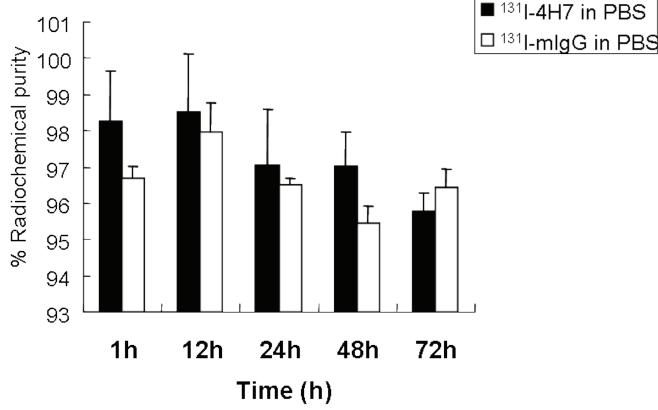



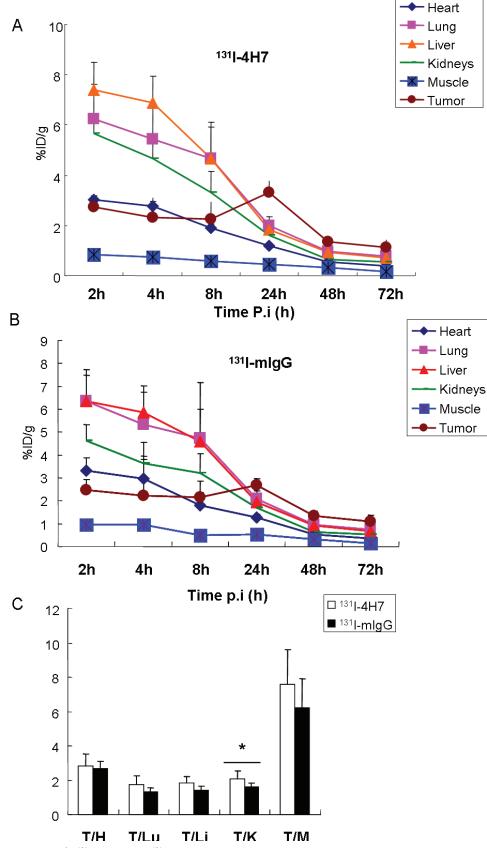

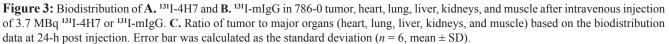

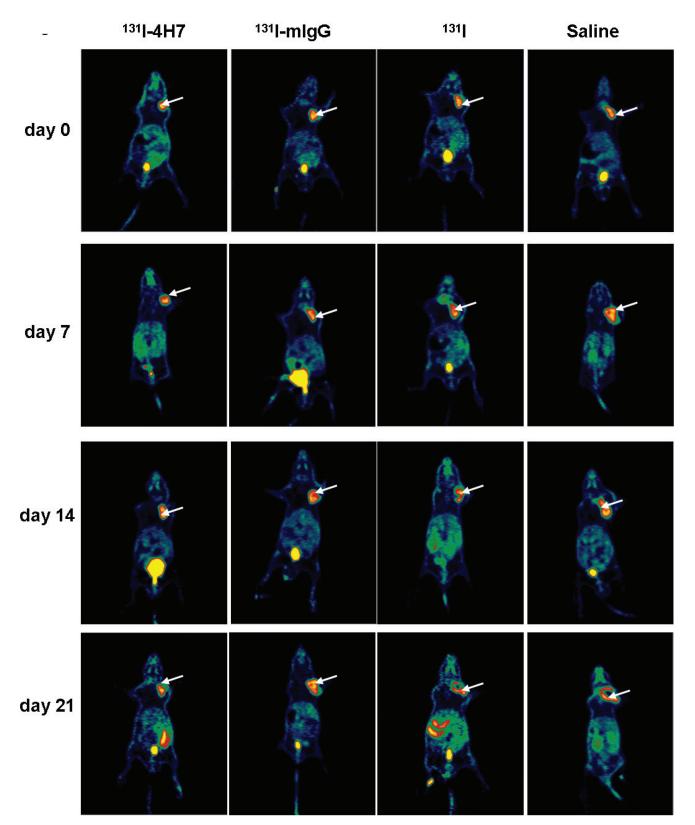

Figure 4: Representative decay-corrected whole-body PET-CT images of the effect of drugs on tumor growth. Nude mice with renal cell carcinoma (RCC) xenografts were injected with saline, ¹³¹I, ¹³¹I-mIgG, or ¹³¹I-4H7. Tumor growth was monitored on days 0, 7.0, 14, and 21. Representative images are shown (n = 4).

static PET-CT at different time points after intravenous injection. Rapid growth was observed in the groups treated with saline and ¹³¹I, in contrast, slow growth was observed in mice treated with ¹³¹I-4H7 and ¹³¹I-mIgG. Group treated with ¹³¹I-4H7 grew more slowly than those treated with ¹³¹I-mIgG (Figure 4 and Supplementary Table 1).

Effect of ¹³¹I-4H7 on tumor xenograft growth

The effect of ¹³¹I-4H7, ¹³¹I-mIgG, ¹³¹I, and saline on tumor xenograft growth in nude mice is shown in Figure 5 (and Supplementary Table 2). Rapid growth was observed in the group treated with saline and ¹³¹I; the tumors were 2.23, 3.21, 6.09, and 7.94 times and 2.30, 3.21, 5.55, and 7.77 times the size of the original at days 7.0, 14, 21, and 28, respectively. The growth curves of ¹³¹I-4H7 and ¹³¹I-mIgG groups were also different, with tumors reaching 1.46 to 1.66, 2.54 to 2.62, 3.18 to 4.15, and 3.44 to 5.53 times the original size, respectively, at days 7.0, 14, 21, and 28.

A paired Student's *t* test revealed a significant difference between the group treated with saline and the groups treated with ¹³¹I-4H7 and ¹³¹I-mIgG at day 28, while there was no difference between the saline group and ¹³¹I group. This shows that treatment with ¹³¹I-4H7 and ¹³¹I-mIgG significantly inhibited tumor growth and changed the original growth rate of the xenografted tumors, and that the inhibiting effect was more significant in the ¹³¹I-4H7 group. At day 28, the group treated with ¹³¹I-4H7 showed a 55.19% inhibition of tumor growth (Supplementary Table 3). There was also a significant difference between the group injected with ¹³¹I-4H7 and that injected with ¹³¹I-mIgG (31.92%) (Supplementary Table 3), which suggested that ¹³¹I-4H7 acted more significantly to suppress tumor growth than ¹³¹I-mIgG.

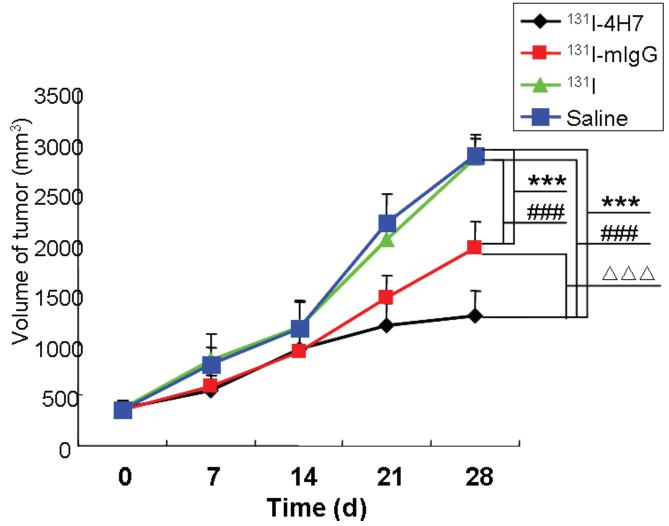

Figure 5: The effect of drugs on tumor growth. Nude mice with renal cell carcinoma (RCC) xenografts were injected with saline, ¹³¹I, ¹³¹I-mIgG, or ¹³¹I-4H7. Tumor growth was monitored over 28 d. Data are mean \pm SD, n = 8 (***: p < 0.001, ¹³¹I, ¹³¹I-mIgG, and ¹³¹I-4H7 group vs. Saline group. ^{###}: p < 0.001, ¹³¹I-mIgG, and ¹³¹I-4H7 group vs. ¹³¹I group. ^{ΔΔΔ}: p < 0.001, ¹³¹I-4H7 group vs. ¹³¹I-mIgG group).

Hematoxylin-eosin staining

The saline- and ¹³¹I-treated groups were characterized by well-developed proliferations of ccRCC cells, with a compact arrangement and diffusely distributed invading cancer nests; the nuclei were of various sizes and there was no apparent necrosis in the cancer tissue (Figure 6A-6B). The ¹³¹I-4H7 and ¹³¹I-mIgG treated groups were characterized by a large field of ccRCC cell necrosis, with dying tumor cells undergoing vacuolar degeneration of the cytoplasm (Figure 6C-6D). There were more regions of necrosis in the ¹³¹I-4H7 group than in the ¹³¹I-mIgG group (Figure 6C-6D).

DISCUSSION

RCC is the most common malignant tumor in the adult kidney and its incidence increases annually. RCC is a heterogeneous group of cancers with disparate genetic and molecular alterations underlying the various recognized histological subtypes. Considering that RCC possesses multiple drug-resistant genes and is not sensitive to traditional chemotherapy and radiotherapy, prognosis of advanced RCC remains poor, with <10% of patients still living 5.0 years after diagnosis of the metastatic disease [9, 10]. Monoclonal antibodies are often directed toward cell-surface molecules and can be radiolabeled for the imaging or treatment of cancer and other ailments [19-21].Targeted agents against VEGF, VEGFR, or mTOR continue to play a crucial role in the management of metastatic ccRCC [22].

B7-H3 was discovered firstly by Chen in 2001 [11]; however, the physiological and pathological role of B7-H3 is far less well known and both stimulatory and inhibitory effects have been described for this ligand. Recent studies have indicated that B7-H3 overexpression was found in several tumors, such as prostate cancer, non-small-cell lung carcinoma, and RCC. In addition, B7-H3 is expressed in both RCC cells and tumor vessels and was marked as

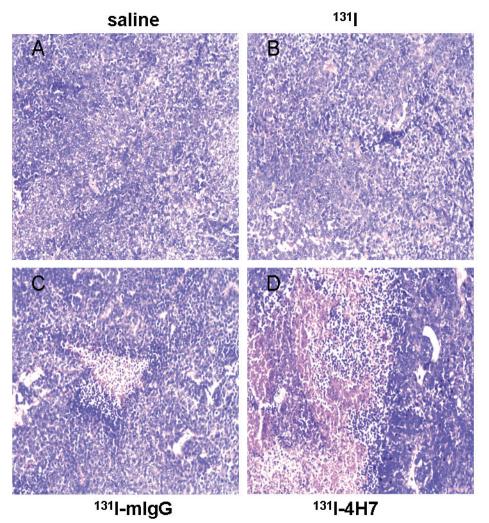

Figure 6: Samples dissected from renal cell carcinoma (RCC) cells treated with ¹³¹I-4H7, ¹³¹I-mIgG, ¹³¹I, or saline were sectioned and stained with hematoxylin-eosin for visualization of general morphology. Representative images are shown (n = 8). Cells were treated with A. saline, B. ¹³¹I, C. ¹³¹I-mIgG, and D. ¹³¹I-4H7.

expressed in RCC vasculatures in some studies as high as 98% [15], which indicates that B7-H3 could act as a potent new cancer vessel-specific carrier to selectively deliver antiangiogenic or vascular-disrupting agents to diseased tissues, minimize any potential side effects, and could help predict the clinical outcome of using different targeted agents in the treatment of RCC.

In the present study, the level of B7-H3 expression was higher in the tumor cells, tumor vasculatures, and stroma of the ccRCC samples than in normal renal specimens, which was consistent with previous studies, providing a theoretical basis for ¹³¹I-labeled targeted radiotherapy for RCC using B7-H3 monoclonal antibody (4H7) as a carrier. The biodistribution studies indicated that the radiochemical purities of both ¹³¹I-4H7 and ¹³¹I-mIgG were >95%, and the stability of both traces in PBS was >95% after incubating for 72 h. Moreover, the tissue distribution experiments showed that ¹³¹I-4H7 was markedly absorbed by tumor tissue in tumor-bearing nude mice, reaching a maximal uptake rate (3.32% ID/g)at 24 h after intravenous injection. The retention of ¹³¹I-4H7 was such that at 72 h, the uptake rate remained at 1.13% ID/g, indicating that 4H7 kept its activity after being radioiodinated by ¹³¹I, which showed that it could be absorbed by RCC tissues and suggested that it might make a useful clinical candidate for a RCC-targeting treatment option. All normal tissue concentrations decreased over time but this did not occur to a great extent in the tumors. It might be possible that the uptake rate of ¹³¹I-4H7 does not distinctly reflect the accumulation of 4H7 in vivo because of the many enzymes that can accelerate the catabolism and deiodination of ¹³¹I-4H7 in normal tissue, but in tumors, this does not appear to be the case, and the accumulation of ¹³¹I-4H7 is gradually increased by the action of B7-H3. This is advantageous to the treatment of the tumors with radiotherapy.

Our therapeutic experiments showed that ¹³¹I-4H7 and ¹³¹I-mIgG treatment through intravenous injection could inhibit tumor growth and alter the ultrastructure and histopathology of RCC cells, resulting in irreversible injury and wide necrosis, and that the therapeutic effect was more pronounced in the ¹³¹I-4H7 group than in the ¹³¹I-mIgG group. The results indicated that the targeted effect of ¹³¹I-4H7 is better than that in ¹³¹I-mIgG. Moderate energy β-particles from ¹³¹I-4H7 targeted to tumor vasculatures in vivo were sufficiently damaging to tumor vasculatures, which could lead to damaging tumor angiogenesis, causing the hypoxic ischemia necrosis of tumor cells. Several researches have indicated that cancer cell-specific B7-H3 expression in ccRCC is ~20% [13, 15], although lower than that in tumor vasculatures, and that the direct cytotoxic effect on ccRCC cells of ¹³¹I-4H7 cannot be completely ruled out.

In the therapeutic experiments, ¹³¹I-4H7 treatment could inhibit tumor growth and cause irreversible injury to RCC cells and tumor vasculatures, but we did not find

tumor regression in the ¹³¹I-4H7 group, which could be related to the dose of ¹³¹I-4H7, which might not have been sufficient (Supplementary Figure 1). Further studies are needed to clarify the effect of different doses of ¹³¹I-4H7 on tumor growth. Meanwhile, there was no metastasis in tumor-bearing nude mice treated with ¹³¹I-4H7 and the other three agents, which indicated that the dose of ¹³¹I-4H7 was correct and safe.

In conclusion, our results indicate that the radiobiological effect of ¹³¹I-4H7 is stable and ¹³¹I-4H7 did suppress the development of human RCC xenografted tumors in nude mice at day 28, which might provide a new candidate for B7-H3 receptor-mediated targeted radiotherapy in human ccRCC.

MATERIALS AND METHODS

Clinical sample collection

Twenty-six patients with ccRCC who underwent surgery for radical nephrectomy were included in the study. Paired samples of ccRCCs and adjacent normal tissues were immediately placed on ice, partitioned, and fixed in 10% formalin. Patients were excluded from the study if they had received chemotherapy or radiation therapy before the surgical procedure or had undergone previous renal surgery. ccRCC specimens were confirmed by postoperative pathological diagnosis. Written informed consent was obtained from each patient and this study was approved by the Ethics Committee of The First Affiliated Hospital of Soochow University and Huai'an First People's Hospital of Nanjing Medical University, China.

Cell culture and animal model

The human ccRCC-derived cell line 786-0 was purchased from the Institute of Cell Research, Chinese Academy of Sciences, Shanghai, China. Cells were cultured in RPMI 1640 medium (Gibco Invitrogen, New York, USA) supplemented with 10% fetal bovine serum (Gibco Invitrogen, New York, USA) at 37°C in an atmosphere of 5.0% CO₂. One hundred twenty male BALB/c nude mice (5-6 weeks old and weighing 20-24 g) were obtained from the West China Experimental Animal Center of Sichuan University. These nude mice were bred under aseptic-specified pathogen-free (SPF) conditions and kept at a constant humidity and temperature (25-28°C). Animal experiments were performed according to protocols approved by the Animal Care and Use Committee and were in compliance with the Guidelines on Animal Welfare of the China National Committee for Animal Experiments. Cells of 786-0 (2.0 x 107) in 0.2 mL normal sodium were injected subcutaneously into the right axilla region of the mice. When the tumors reached

8.0 mm in diameter (1.0-2.0 weeks after inoculation), the tumor-bearing mice were used for biodistribution and therapeutic studies.

B7-H3 monoclonal antibody ¹³¹I labeling

B7-H3 monoclonal antibody (4H7) was constructed and prepared as previously described [23]. Na¹³¹I (37 TBq/L) was obtained from the Jiangsu Institute of Nuclear Medicine (China). To prepare the mixture, 100 µL 4H7 were dissolved in 150 µL phosphate buffered saline (PBS, pH 7.4) and mixed with 150 µL Na131I (approximately 185 MBq). The solution was mixed with 10 µL chloramine-T and vortexed for 60 s, after which the reaction was immediately halted using 100 µL partial glue solution. The product was purified by column (Bio-Gel P-2 resin, 300×10 mm) with PBS. The peak ¹³¹I-4H7 solution was collected and refiltered through a 0.22-µm membrane. Using Xinhua I filter paper developed with 1:1 acetone and saline, a chromatographic assay of radiochemical purity was performed. Using the same procedure described above, 10 µL murine IgG (mIgG, isotype-matched control; Sigma-Aldrich Corp., St. Louis, MO, USA) were also labeled with ¹³¹I as the negative control. The stability of ¹³¹I-4H7 and ¹³¹I-mIgG in PBS was studied at different time points and the percentage of parent tracer was determined by radio-thin layer chromatography.

Biodistribution studies

The tumor-bearing nude mice were randomly divided into two groups of 36 mice each and 3.7 MBq (0.1 mCi) ¹³¹I-4H7 and ¹³¹I-mIgG, respectively, were injected into the tail vein of each. The mice were then sacrificed at 2.0, 4.0, 8.0, 24, 48, and 72 h after injection. The heart, lungs, kidneys, liver, muscle, and tumor were removed, weighed, and assayed for the ¹³¹I-4H7 and ¹³¹I-mIgG uptake rate. The uptake rate was determined by the percentage of radioactivity contained within each gram of tissue compared to the total radioactivity injected into the body. The tumor/nontumor tissue radioactive count (T/ NT) was then calculated.

Therapeutic studies

Groups and treatments

From 3.0 d before the experiment until its end, 48 nude mice with xenografted tumors (8-10 mm in diameter) were orally administered 1.0% K¹³¹I to block free ¹³¹I uptake by the thyroid. During this time, these mice were fed under SPF conditions. According to body weight and tumor size, the animals were divided into four experimental groups of 12 mice each, which were respectively treated with 0.2 mL saline, 0.2 mL ¹³¹I (7.4 MBq), 0.2 mL ¹³¹I-4H7 (7.4 MBq), or 0.2 mL ¹³¹I-mIgG (7.4 MBq) injected into the tail vein of each. There were no fatalities among the treated mice during the study.

PET-CT imaging studies

Following treatment with ¹³¹I-4H7, ¹³¹I-mIgG, ¹³¹I, and saline in the four groups (four mice each), 16 tumorbearing nude mice were imaged in a supine position with a one-head PET-CT equipped with a pinhole collimator under intraperitoneal injection of 25.0 mg/kg sodium pentobarbital. Static PET-CT images were acquired at days 0, 7.0, 14, and 21 among the four groups.

Tumor measurements

Following treatment with ¹³¹I-4H7, ¹³¹I-mIgG, ¹³¹I, and saline of the four groups (eight mice each), xenografted tumors were measured for long dimension and short dimension once a day for 4.0 d and then every 3.0 d for 28 d. Tumor volume was calculated as follows:

Volume = $1/2 \times \text{long dimension (cm)} \times (\text{short dimension [cm]})^2$

to draw the growth curve and observe tumor growth [20]. All mice were sacrificed at day 28 and the tumors were removed and weighed. We regarded saline group as the control group, while groups of ¹³¹I-4H7, ¹³¹I-mIgG, and ¹³¹I were all treated groups. The following formula was used to calculate the rate of tumor suppression:

Rate of tumor inhibition (100%) = (1 - mean tumor)weight of treated group/mean tumor weight of control group) × 100% [24].

Hematoxylin-eosin staining and immunohistochemical analysis

Clinical specimens and tumor xenograft specimens were fixed in 10% formalin and embedded in paraffin. We cut the paraffin-embedded specimens into sections of 5.0 µm and stained with hematoxylin and eosin (HE) for general morphological observation. Immunohistochemical (IHC) staining was performed using a rabbit-specific horseradish peroxidase/diaminobenzidine detection IHC kit (Abcam, Cambridge, UK) according to the manufacturer's protocol. Tissue sections were stained with anti-B7H3 (Abcam, Cambridge, UK, 1:200 dilution) for 30 min at room temperature, followed by incubation with secondary rabbit-specific HRP-conjugated antibodies for B7-H3 staining. Samples were visualized using a Nikon Eclipse 80i upright microscope (Nikon, Tokyo, Japan).

Statistical analyses

Quantitative data are expressed as the mean \pm SD. Means were compared using a one-way analysis of variance and Student's *t* test. *p* values < 0.05 were considered statistically significant.

Ethical standards

All procedures performed in studies involving human participants were in accordance with the ethical standards of the research committee of Soochow University and Nanjing Medical University, China. All participants gave written informed consent before participating in the study.

All animal and tissue sample experiments were performed in accordance with the guidelines of the National Institutes of Health and Soochow University with procedures (ID: 2012074) approved by the Institutional Animal Care and Use Committee of the university.

ACKNOWLEDGMENTS

We thank GW, YW, and JH, who conceived of and designed the experiments and GW, who performed the experiments, analyzed the data, and wrote the paper. We also thank ZW, YW, and XL, who contributed the reagents, materials, and analysis tools. All authors read and approved the final manuscript. We also thank Dr. Amal Kumar Ghimeray and Prof. Weicheng Hu for assisting in preparation of this manuscript.

CONFLICTS OF INTEREST

The authors claim that there are no conflicts of interest related to this study.

FUNDING

This work was supported by grants from the National Natural Science Foundation of China (81272839, 81472401), Huai'an 2013 Annual Promotion Project for Science and Technology International Cooperation (HG201305), General Project Foundation of Nanjing Medical University (2015NJMU160).

REFERENCES

- 1. Rini BI, Campbell SC, Escudier B. Renal cell carcinoma. Lancet. 2009; 373: 1119-1132.
- Chow WH, Devesa SS, Warren JL, Fraumeni JF Jr. Rising incidence of renal cell cancer in the United States. JAMA. 1999; 281: 1628-1631.
- Hollingsworth JM, Miller DC, Daignault S, Hollenbeck BK. Rising incidence of small renal masses: a need to reassess treatment effect. J Natl Cancer Inst. 2006; 98: 1331-1334.
- Hollingsworth JM, Miller DC, Daignault S, Hollenbeck BK. Five-year survival after surgical treatment for kidney cancer: a population-based competing risk analysis. Cancer. 2007; 109: 1763-1768.

- Gupta K, Miller JD, Li JZ, Russell MW, Charbonneau C. Epidemiologic and socioeconomic burden of metastatic renal cell carcinoma (mRCC): a literature review. Cancer Treat Rev. 2008; 34: 193-205.
- Siegel RL, Miller KD, Jemal A. Cancer Statistics, 2015. Ca Cancer J Clin. 2015; 65: 5-29.
- Kovacs G, Akhtar M, Beckwith BJ, Bugert P, Cooper CS, Delahunt B, Eble JN, Fleming S, Ljungberg B, Medeiros LJ, Moch H, Reuter VE, Ritz E, et al. The Heidelberg classification of renal cell tumors. J Pathol. 1997; 183: 131-133.
- Störkel S, Eble JN, Adlakha K, Amin M, Blute ML, Bostwick DG, Darson M, Delahunt B, Lczkowski K. Classification of renal cell carcinoma: Workgroup No.1. Union Internationale Contre le Cancer (UICC) and the American Joint Committee on Cancer (AJCC). Cancer. 1997; 80: 987-989.
- Bukowski RM. Natural history and therapy of metastatic renal cell carcinoma: the role of interleukin-2. Cancer. 1997; 80: 1198-1120.
- Zisman A, Pantuck AJ, Wieder J, Chao DH, Dorey F, Said JW, deKernion JB, Figlin RA, Belldegrun AS. Risk group assessment and clinical outcome algorithm to predict the natural history of patients with surgically resected renal cell carcinoma. J Clin Oncol. 2002; 20: 4559-4566.
- Chapoval AI, Ni J, Lau JS, Wilcox RA, Files DB, Liu D, Dong H, Sica GL, Zhu G, Tamada K, Chen L. B7-H3: a costimulatory molecule for T cell activation and IFNgamma production. Nat Immunol. 2001; 2: 269-274.
- Kraan J, van den Broek P, Verhoef C, Grunhagen DJ, Taal W, Gratama JW. Endothelial CD276 (B7-H3) expression is increased in human malignancies and distinguishes between normal and tumour-derived circulating endothelial cells. Br J Cancer. 2014;111: 149-156.
- Crispen PL, Sheinin Y, Roth TJ, Lohse CM, Kuntz SM, Frigola X, Thompson RH, Boorjian SA, Dong H, Leibovich BC, Blute ML, Kwon ED. Tumor cell and tumor vasculature expression of B7-H3 predict survival in clear cell renal cell carcinoma. Clin Cancer Res. 2008; 14: 5150-5157.
- Boorjian SA, Sheinin Y, Crispen PL, Farmer SA, Lohse CM, Kuntz SM, Lerbovich BC, Kwon ED, Frank L. T-cell coregulatory molecule expression in urothelial cell carcinoma: clinicopathologic correlations and association with survival. Clin Cancer Res. 2008; 14: 4800-4888.
- 15. Qin X, Zhang H, Ye D, Dai B, Zhu Y, Shi G. B7-H3 is a new cancer-specific endothelial marker in clear cell renal cell carcinoma. Onco Targets Ther. 2013; 6: 1667-1673.
- Li M, Zhang G, Zhang X, Lv G, Wei X, Yuan H, Hou J. Overexpression of B7-H3 in CD14+ monocytes is associated with renal cell carcinoma progression. Med Oncol. 2014; 31: 349.
- 17. Seaman S, Stevens J, Yang MY, Logsdon D, Graff-Cherry C, St Croix B. Genes that distinguish physiological and

pathological angiogenesis. Cancer Cell. 2007; 11:539-554.

- Kramer K, Kushner BH, Modak S, Pandit-Taskar N, Smith-Jones P, Zanzonico P, Humm JL, Xu H, Wolden SL, Souweidane MM, Larson MM, Cheung NK. Compartmental intrathecal radioimmunotherapy: results for treatment for metastatic CNS neuroblastoma. J Neurooncol. 2010; 97: 409-418.
- Koyama Y, Barrett T, Hama Y, Ravizzini G, Choyke PL, Kobayashi H. *In vivo* molecular imaging to diagnose and subtype tumors through receptor-targeted optically labeled monoclonal antibodies. Neoplasia. 2007; 9: 1021-1029.
- 20. Bullard DE, Schold SC Jr, Bigner SH, Bigner DD. Growth and chemotherapeutic response in athymic mice of tumors arising from human glioma-derived cell lines. J Neuropathol Exp Neurol. 1981; 40: 410-427.

- Dadachova E, Casadevall A. Treatment of infection with radiolabeled antibodies. Q J Nucl Med Mol Imaging. 2006; 50: 193-204
- 22. Lainakis G, Bamias A. Targeting angiogenesis in renal cell carcinoma. Curr Cancer Drug Targets. 2008; 8:349-358.
- 23. Zhang G, Zhou H, Chen Y, Ma H, Fei M, Zhang X. Characterization and application of two novel monoclonal antibodies against 2IgB7-H3: expression analysis of 2IgB7-H3 on dendritic cells and tumor cells. Tissue Antigens. 2005; 66:83-92.
- 24. Lee YS, Bullard DE, Zalutsky MR, Coleman RE, Wikstrand CJ, Friedman HS, Colapinto EV, Bigner DD. Therapeutic efficacy of antiglioma mesenchymal extracellular matrix ¹³¹I-radiolabeled murine monoclonal antibody in a human glioma xenograft model. Cancer Res. 1988; 48: 559-566.